KASLAR



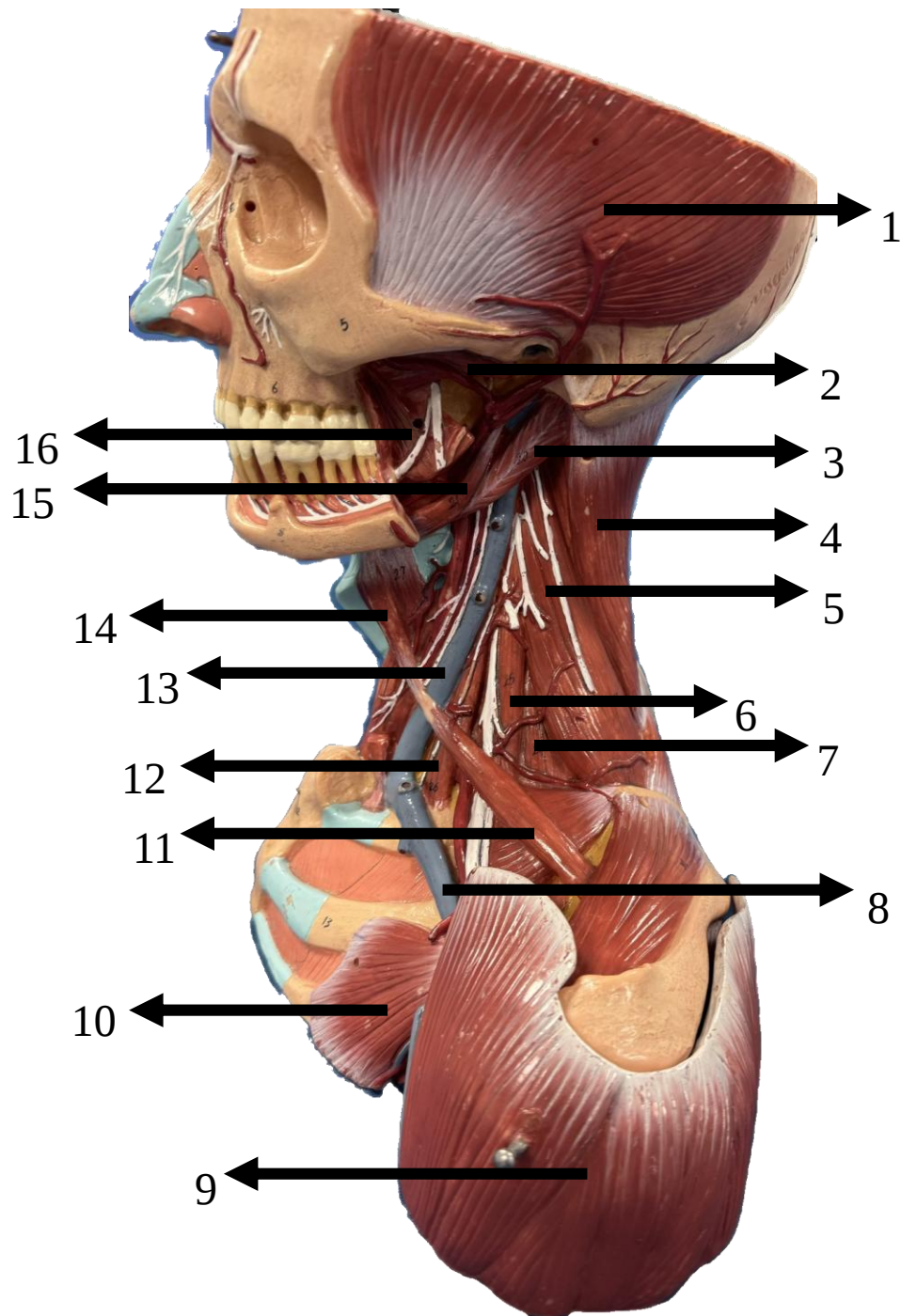

1. Musculus temporalis
2. Musculus pterygoideus lateralis
3. Musculus stylohyoideus
4. Musculus trapezius (pars descendens)
5. Musculus levator scapulae
6. Musculus scalenus medius
7. Musculus scalenus posterior
8. Vena subclavia
9. Musculus deltoideus
10. Musculus pectoralis minor
11. Musculus omohyoideus (venter inferior)
12. Musculus scalenus anterior
13. Vena jugularis interna
14. Musculus omohyoideus (venter superior)
15. Musculus digastricus (venter posterior)
16. Musculus pterygoideus medialis



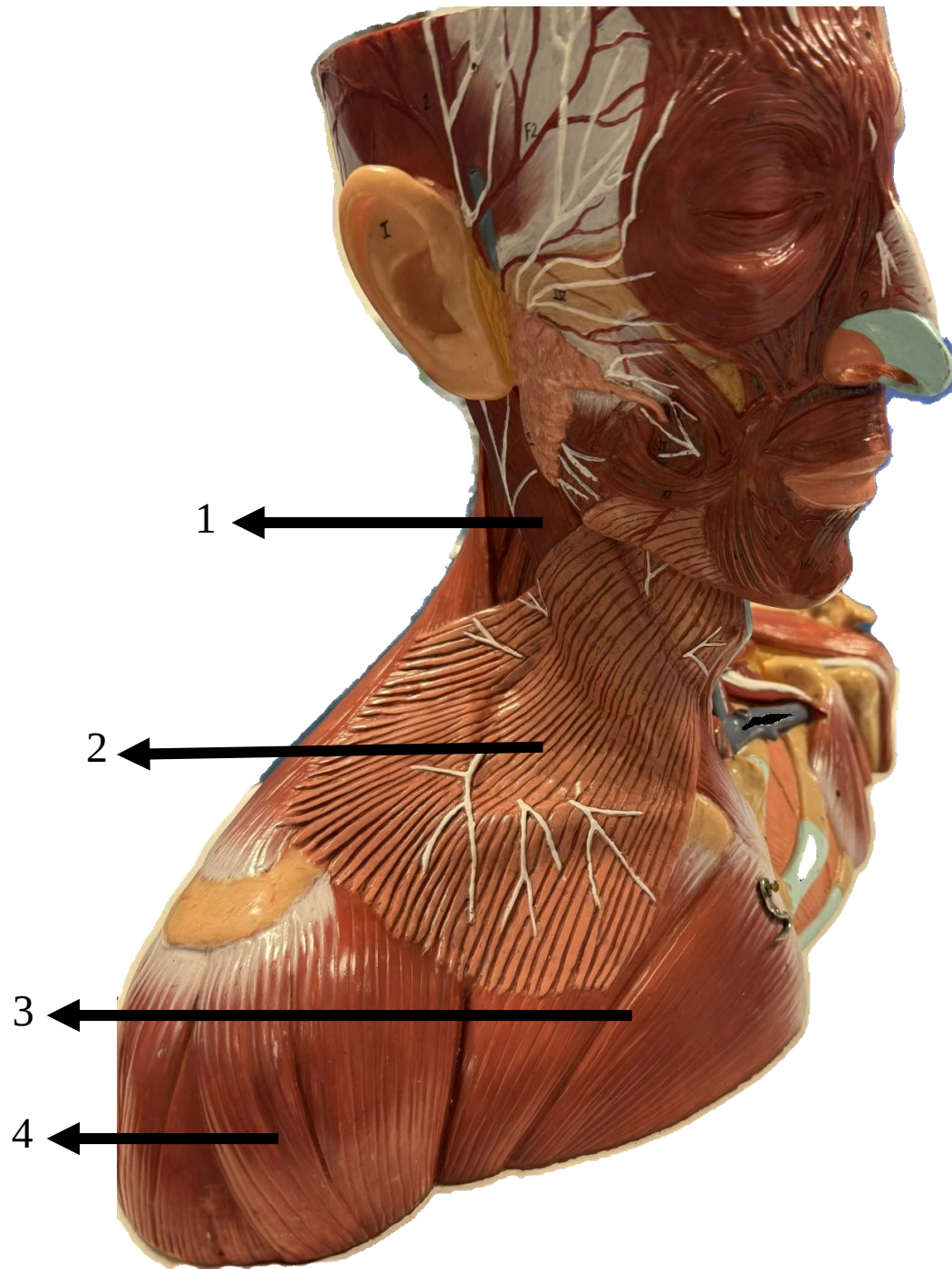

1. Musculus sternocleidomastoideus
2. Musculus platysma
3. Musculus pectoralis majör
4. Musculus deltoideus



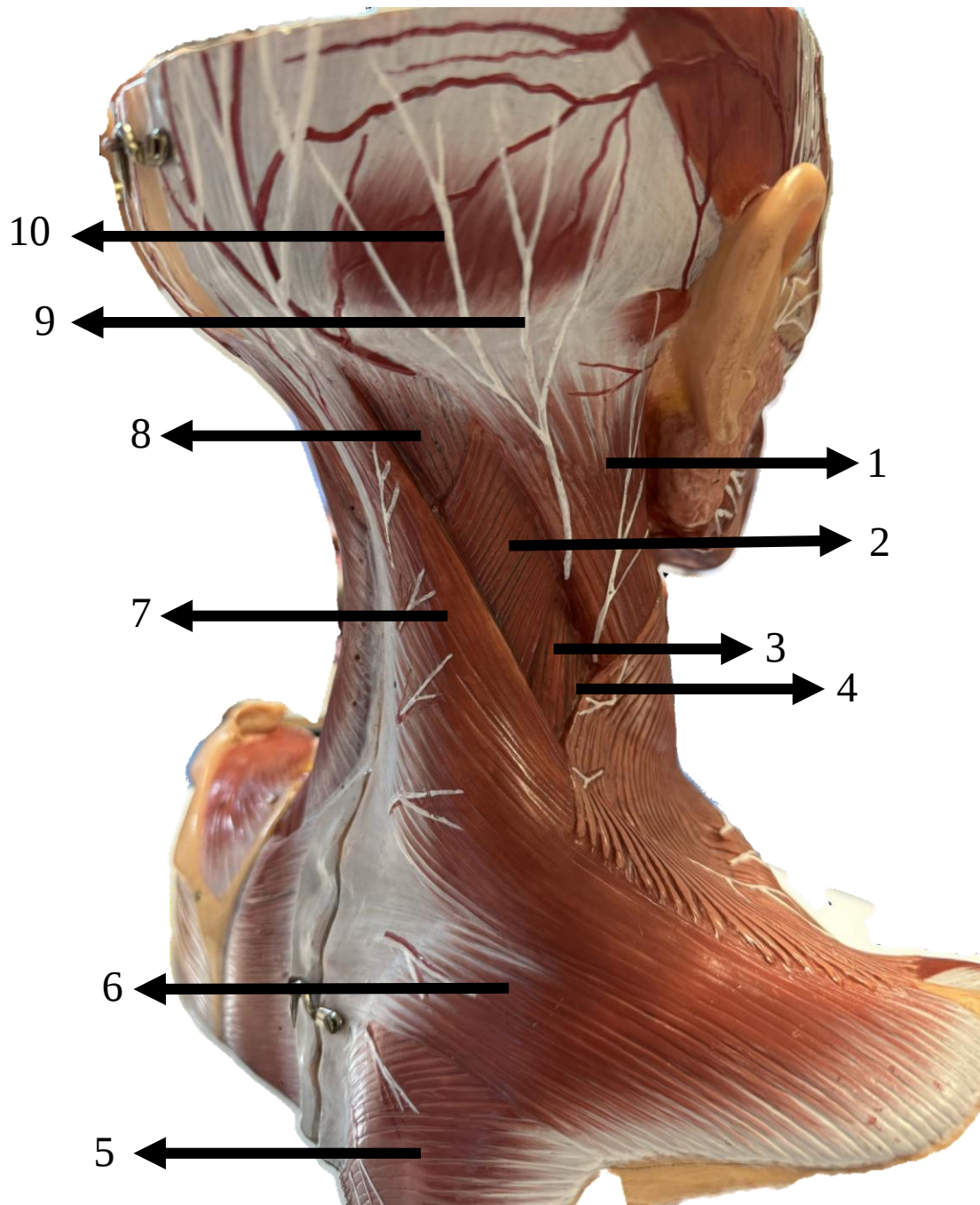

1. Musculus sternocleidomastoideus
2. Musculus splenius capitis
3. Musculus scalenus posterior
4. Musculus scalenus medius
5. Musculus trapezius (pars ascendens)
6. Musculus trapezius (pars transversa)
7. Musculus trapezius (pars descendens)
8. Musculus semispinalis capitis
9. Musculus occipitalis major
10. Musculus occipitofrontalis (pars occipitalis)



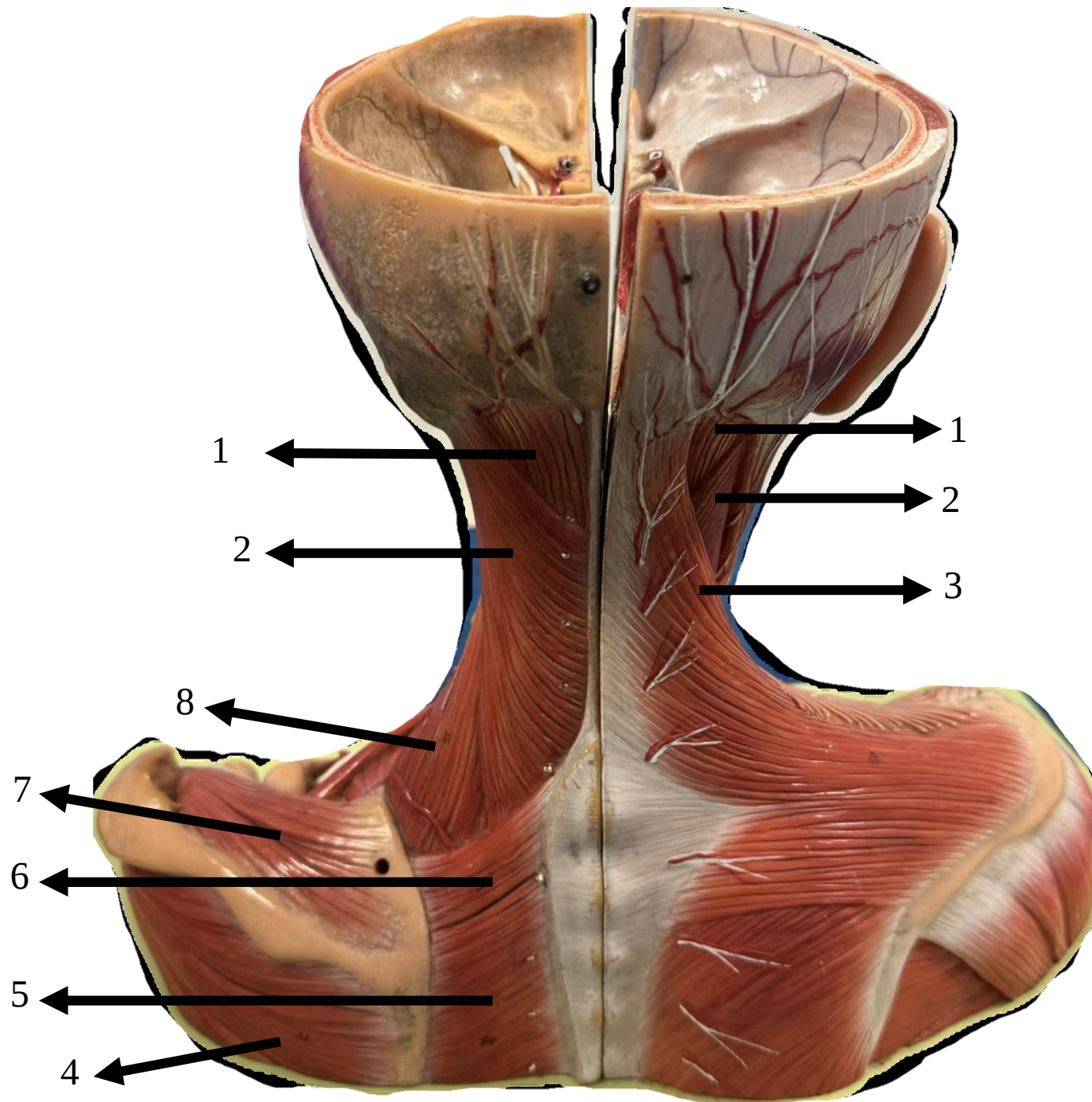

1. Musculus semispinalis capitis
2. Musculus splenius capitis
3. Musculus trapezius (pars descendens)
4. Musculus infraspinatus
5. Musculus rhomboideus majör
6. Musculus rhomboideus minör
7. Musculus infraspinatus
8. Musculus levator scapulae



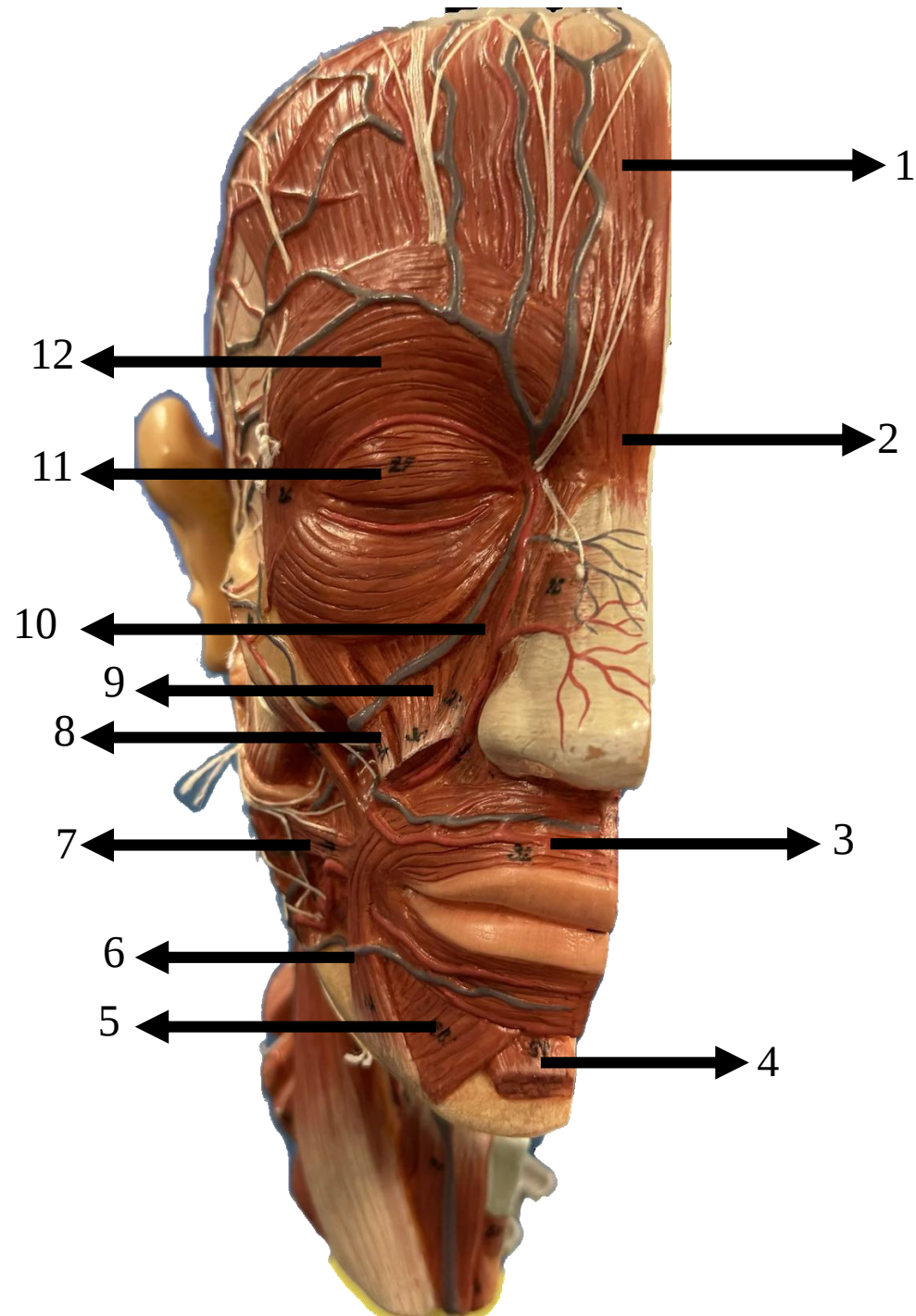

1. Musculus occipitofrontalis (venter frontalis)
2. Musculus procerus
3. Musculus orbicularis oris
4. Musculus mentalis
5. Musculus depressor labii inferioris
6. Musculus depressor anguli oris
7. Musculus risorius
8. Musculus zygomaticus major
9. Musculus zygomaticus minor
10. Musculus levator labii superioris alaeque nasii
11. Musculus orbicularis oculi (pars palpebralis)
12. Musculus orbicularis oculi (pars orbitalis)



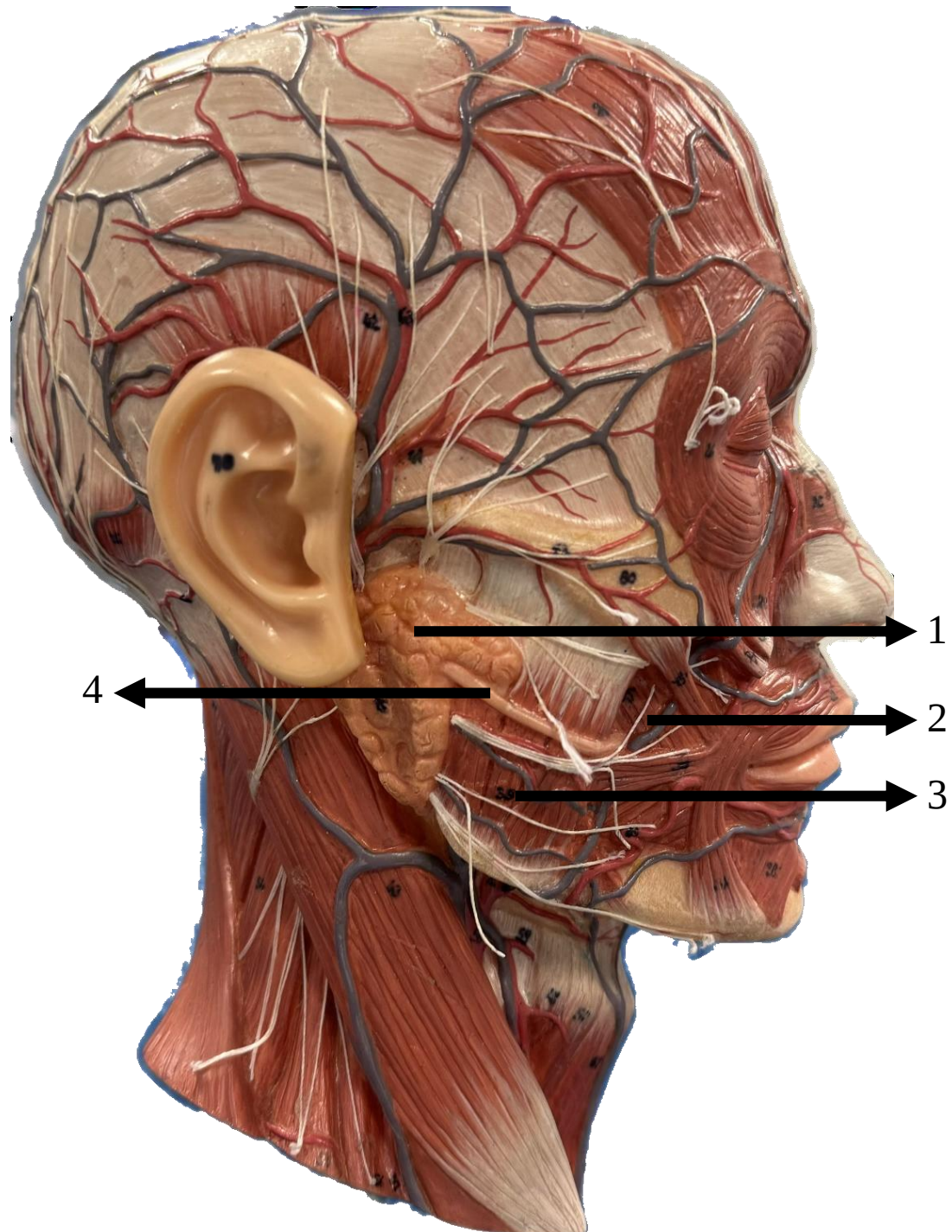

1. Glandulae parotideae
2. Musculus buccinator
3. Musculus masseter
4. Ductus parotideus



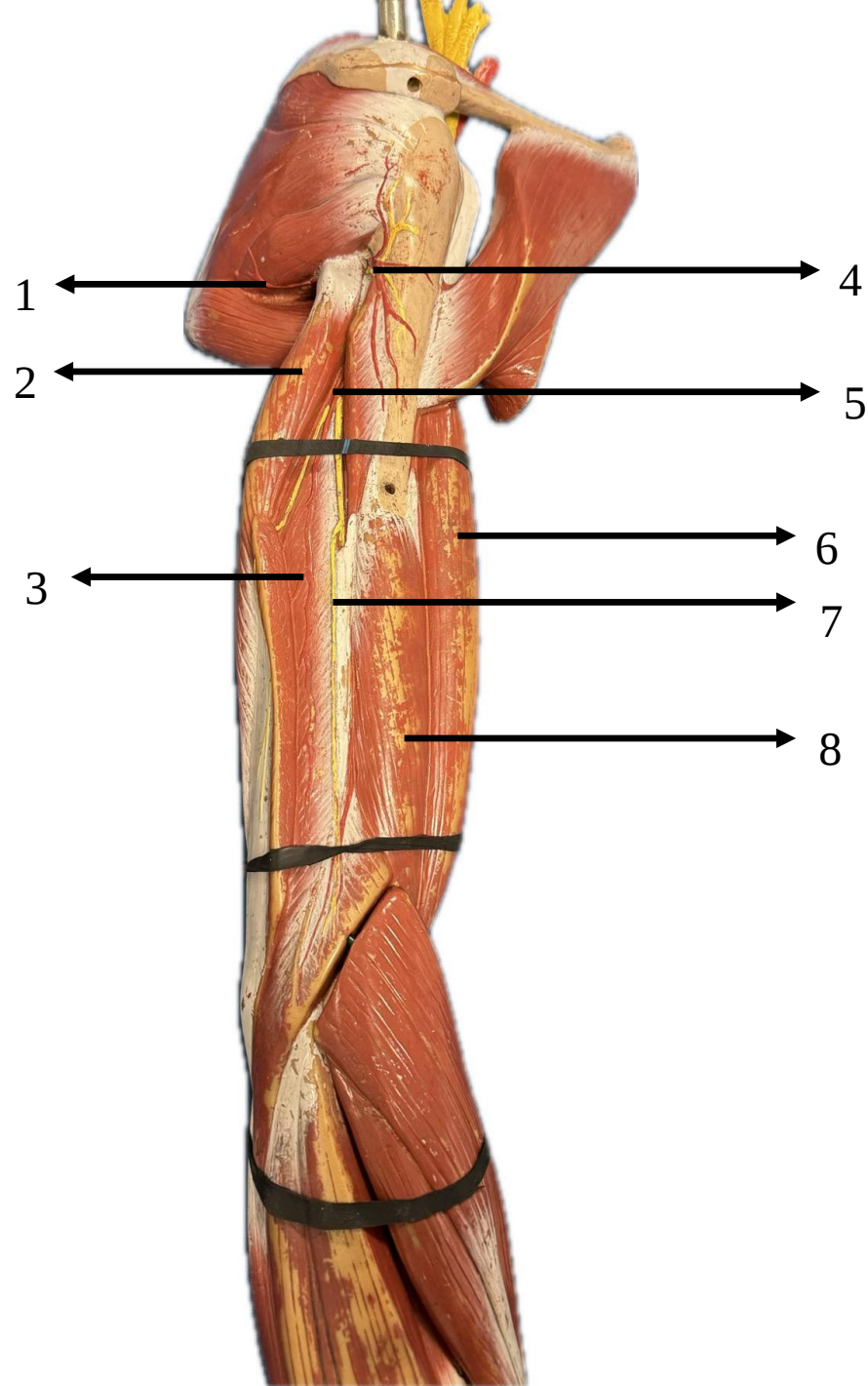

1. Arteria circumflexa scapula
2. Musculus triceps brachii caput longum
3. Arteria collateralis medialis
4. Arteriae circumflexae humeri posteriores
5. Arteria profunda brachii
6. Musculus triceps brachii caput laterale
7. Nervus radialis
8. Musculus triceps brachii caput mediale



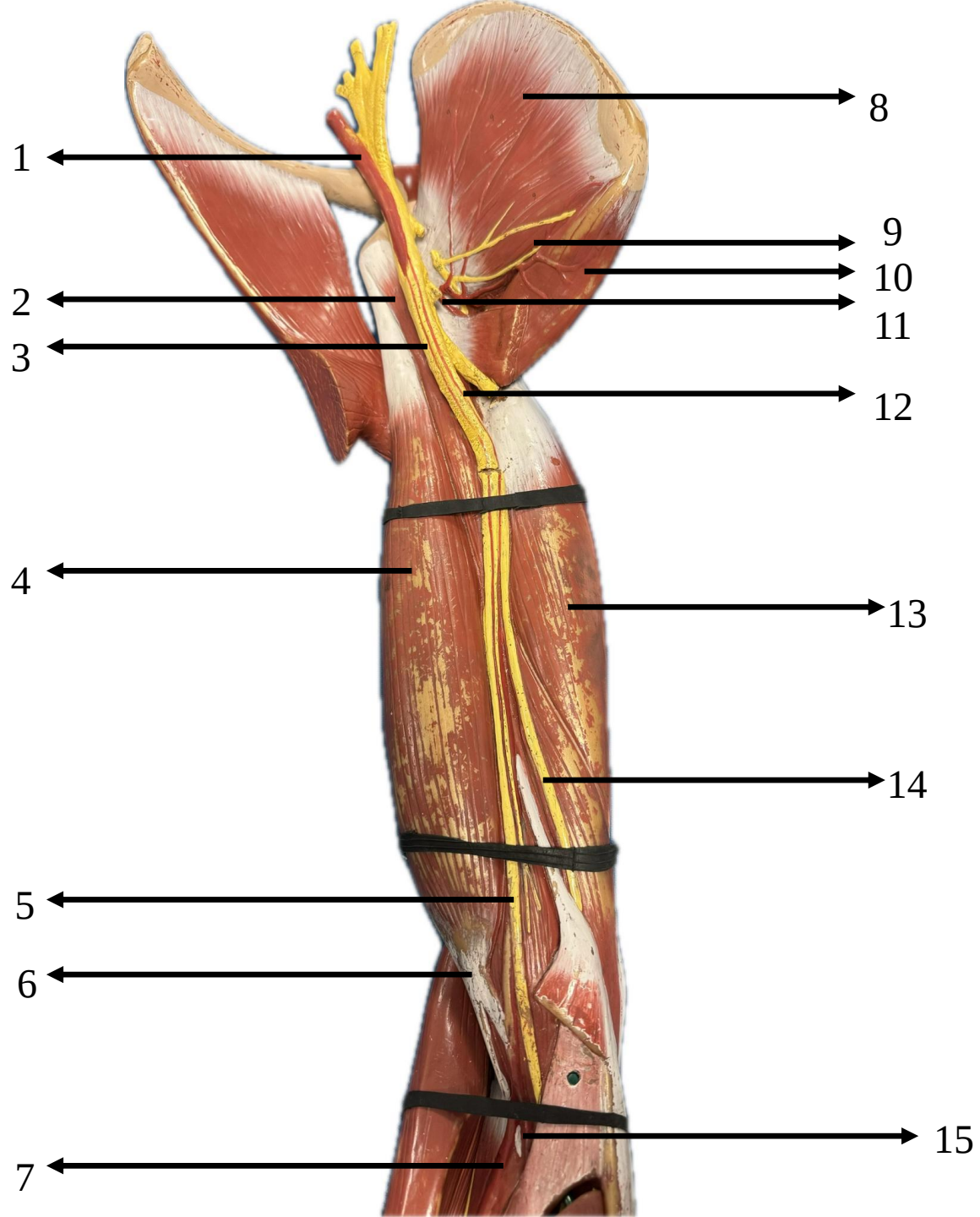

1. Arteria subclavia
2. Musculus coracobrachialis
3. Arteria brachialis
4. Musculus biceps brachii caput longum
5. Nervus medianus
6. Aponeurosis musculi bicipitis brachii
7. Arteria radialis
8. Musculus subscapularis
9. Nervus subscapularis
10. Musculus teres major
11. Nervus axillaris
12. Arteria axillaris
13. Musculus triceps brachii caput longum
14. Nervus ulnaris
15. Arteria ulnaris



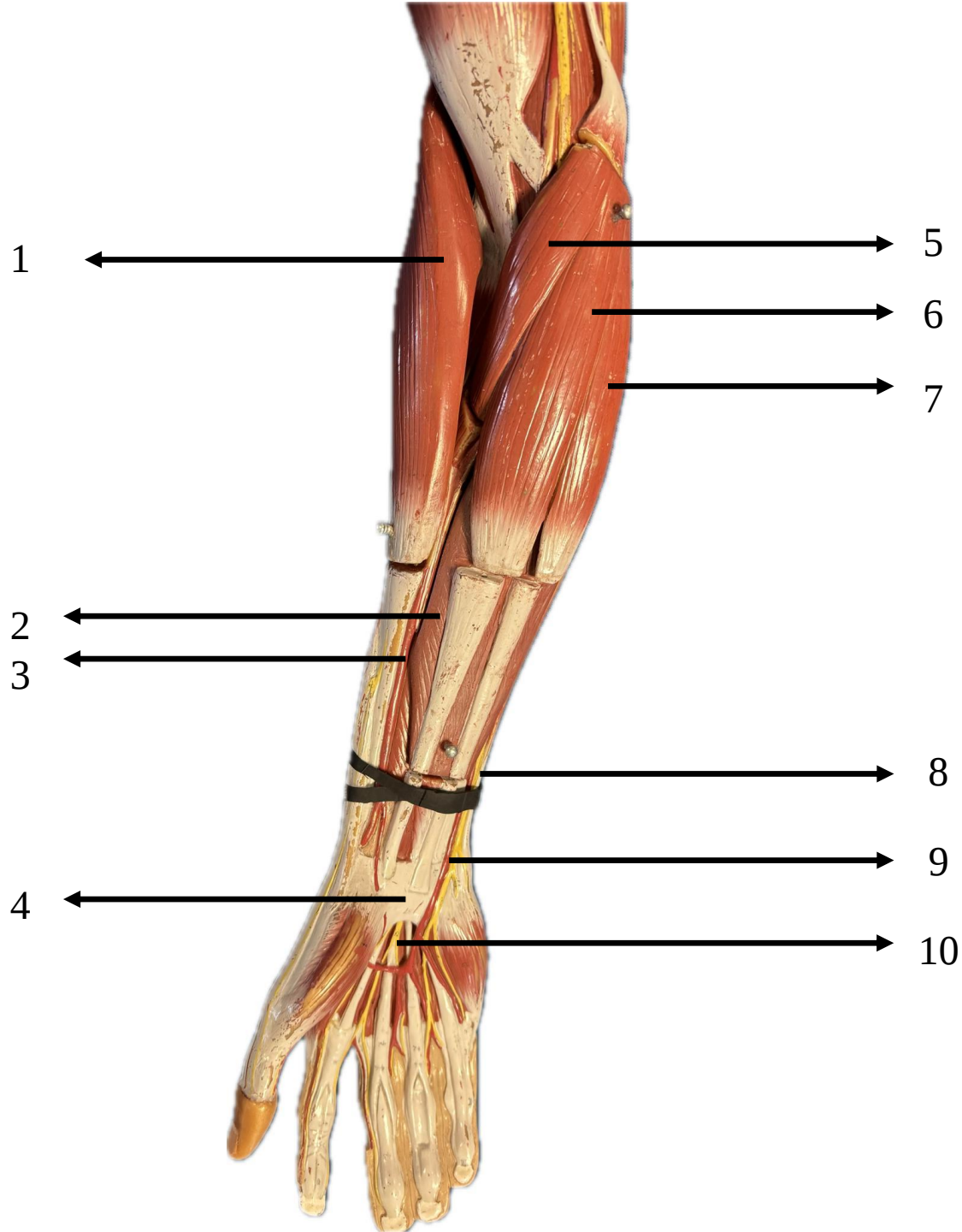

1. Musculus brachioradialis
2. Musculus flexor digitorum superficialis
3. Arteria radialis
4. Ligamentum carpi palmare (retinaculum flexorum)
5. Musculus pronator teres
6. Musculus flexor carpi radialis
7. Musculus palmaris longus
8. Nervus ulnaris
9. Arteria ulnaris
10. Nervus medianus



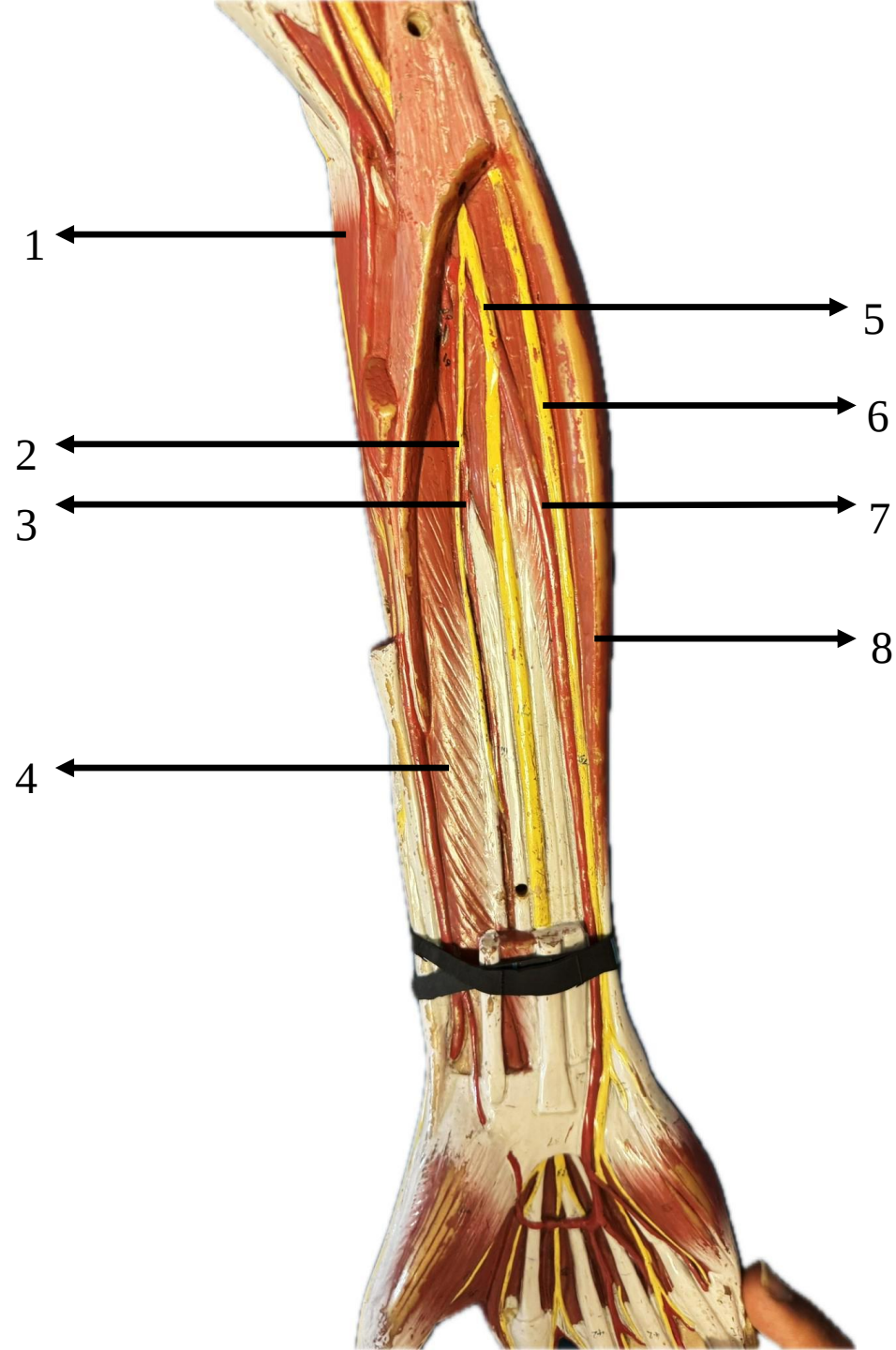

1. Musculus supinator
2. Nervus interossea anterior
3. Arteria interossea anterior
4. Musculus flexor pollicis longus
5. Nervus medianus
6. Nervus ulnaris
7. Arteria ulnaris
8. Musculus flexor digitorum profundus



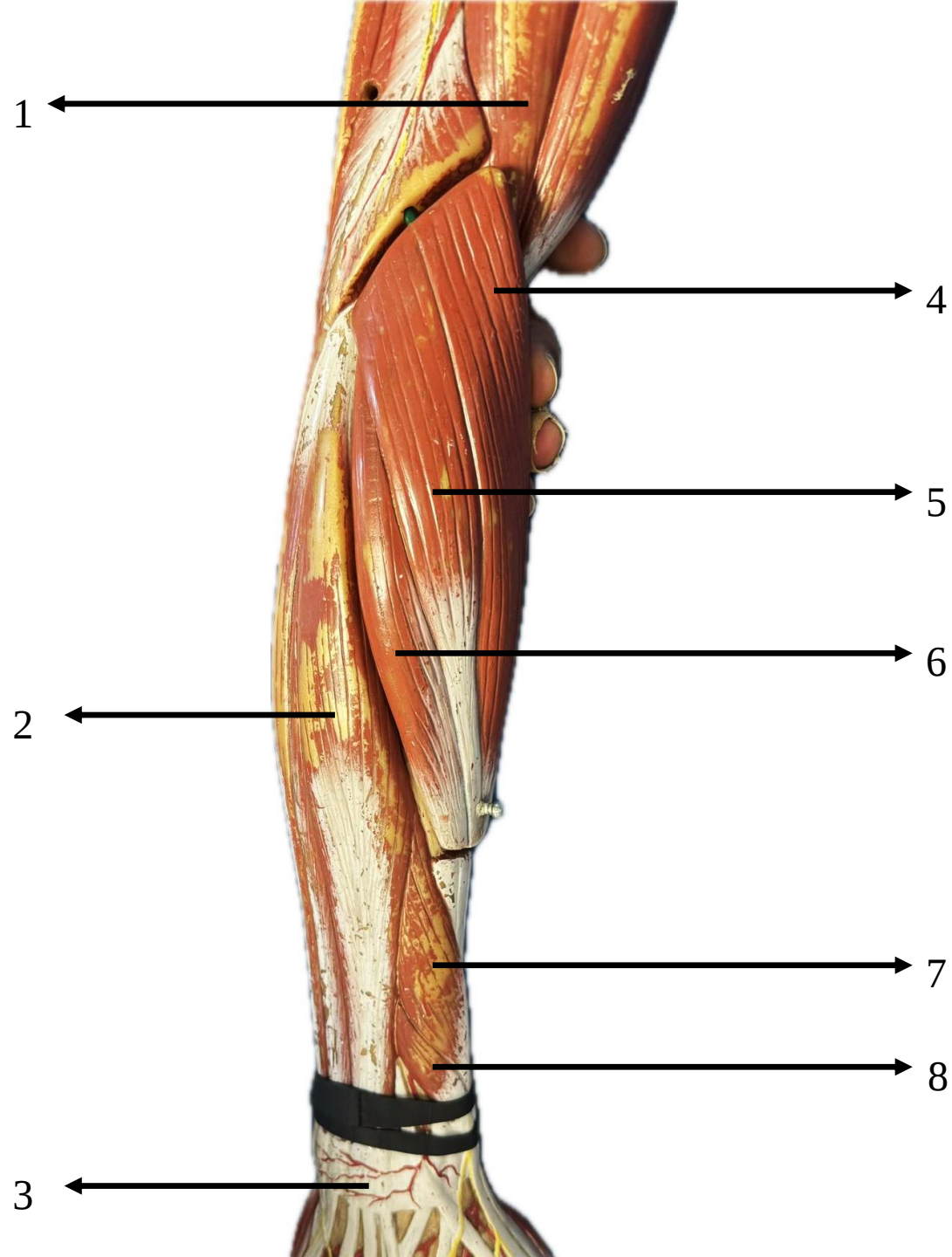

1. Musculus brachialis
2. Musculus extensor digitorum
3. Retinaculum musculorum extensorum
4. Musculus brachioradialis
5. Musculus extensor carpi radialis longus
6. Musculus extensor carpi radialis brevis
7. Musculus abductor pollicis longus
8. Musculus extensor pollicis brevis



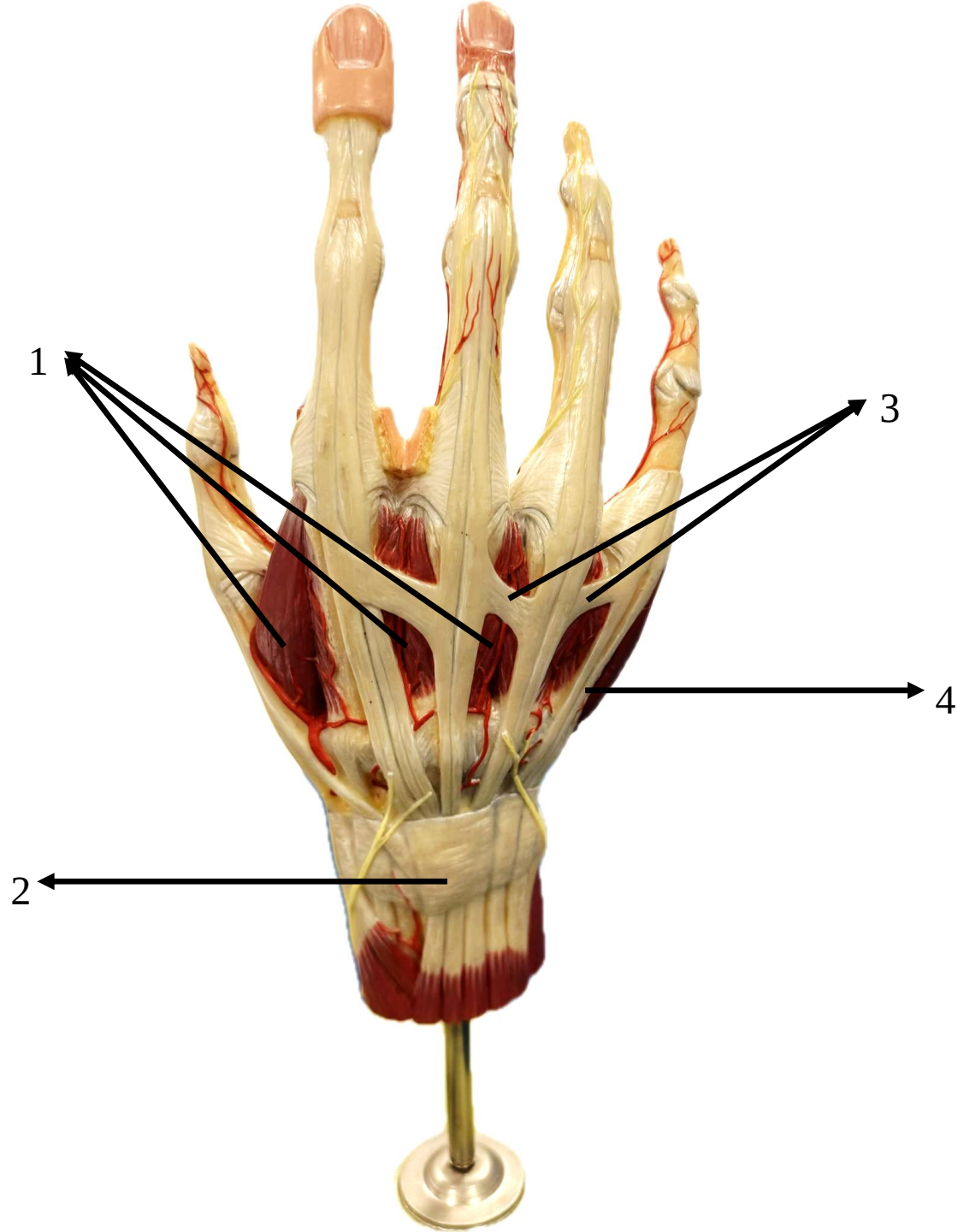

1. Musculi interossei dorsales
2. Retinaculum musculorum extensorum
3. Connexus intertendineus
4. Musculus extensor digiti minimi (tendonu)



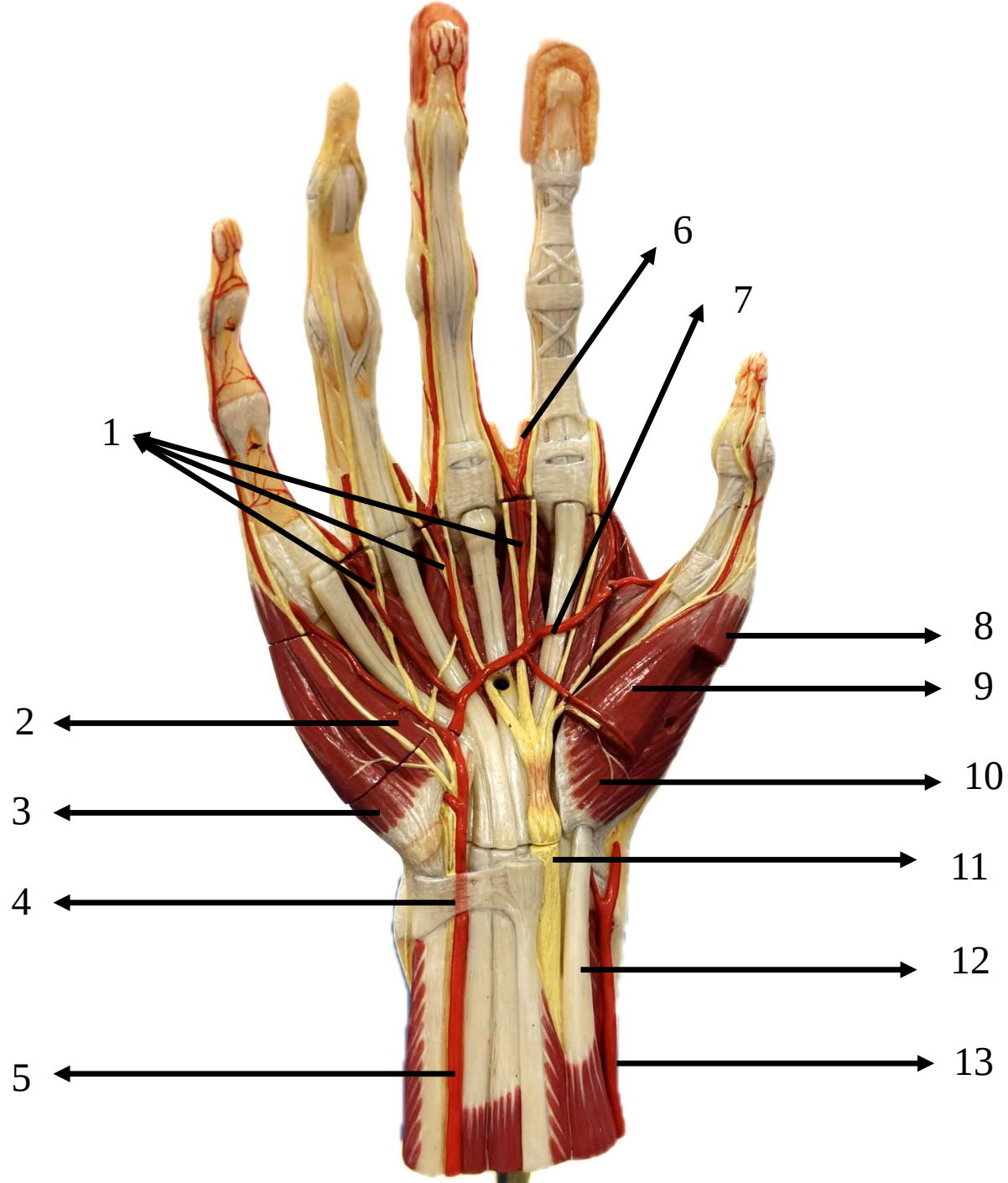

1. Arteria digitalis palmaris communis
2. Musculus flexor digiti minimi brevis
3. Musculus abductor digiti minimi
4. Retinaculum flexorum
5. Arteria ulnaris
6. Arteria digitalis palmaris propria
7. Arcus palmaris superficialis
8. Musculus abductor pollicis brevis (kesilmiş)
9. Musculus flexor pollicis brevis (kesilmiş)
10. Musculus opponens pollicis
11. Nervus medianus
12. Musculus flexor carpi radialis (tendonu)
13. Arteria radialis



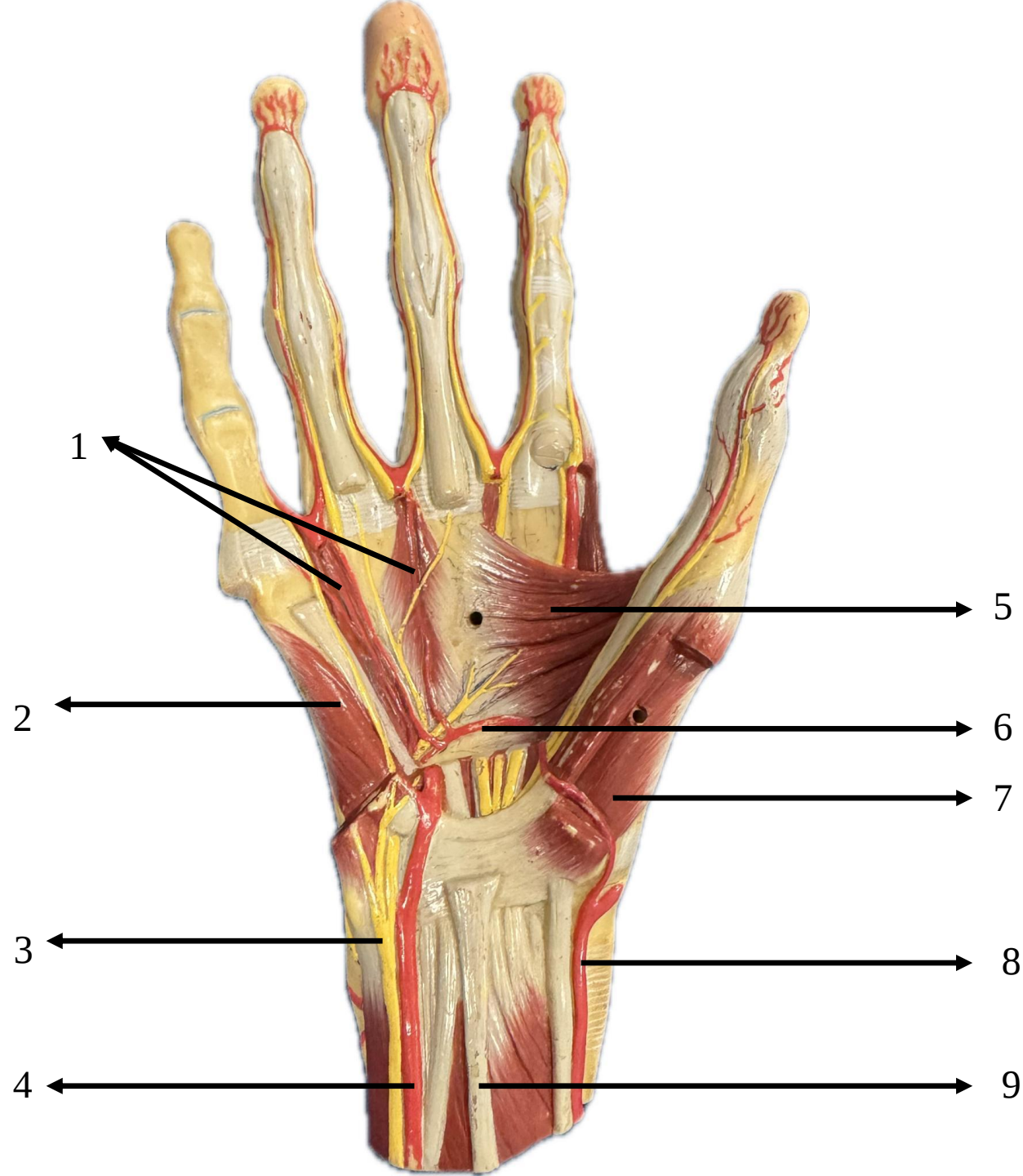

1. Musculi interossei palmares
2. Musculus opponens digiti minimi
3. Nervus ulnaris
4. Arteria ulnaris
5. Musculus adductor pollicis
6. Arcus palmaris profundus
7. Musculus opponens pollicis
8. Arteria radialis
9. Musculus flexor digitorum superficialis, tendo



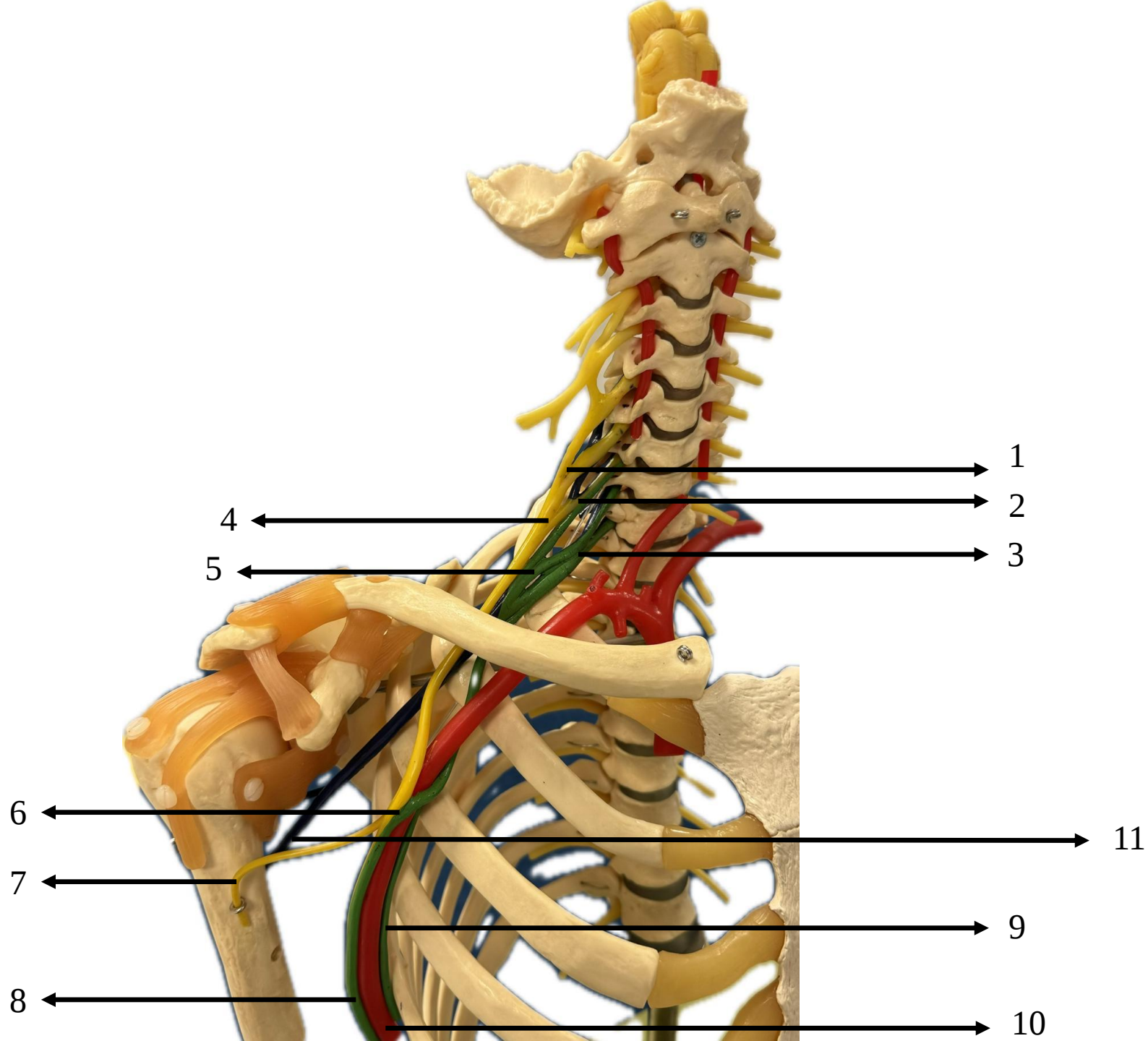

1. Truncus superior
2. Truncus medius
3. Truncus inferior
4. Fasciculus lateralis
5. Fasciculus posterior
6. Fasciculus medialis
7. Nervus musculocutaneus
8. Nervus medianus
9. Nervus ulnaris
10. Arteria axillaris
11. Nervus radialis



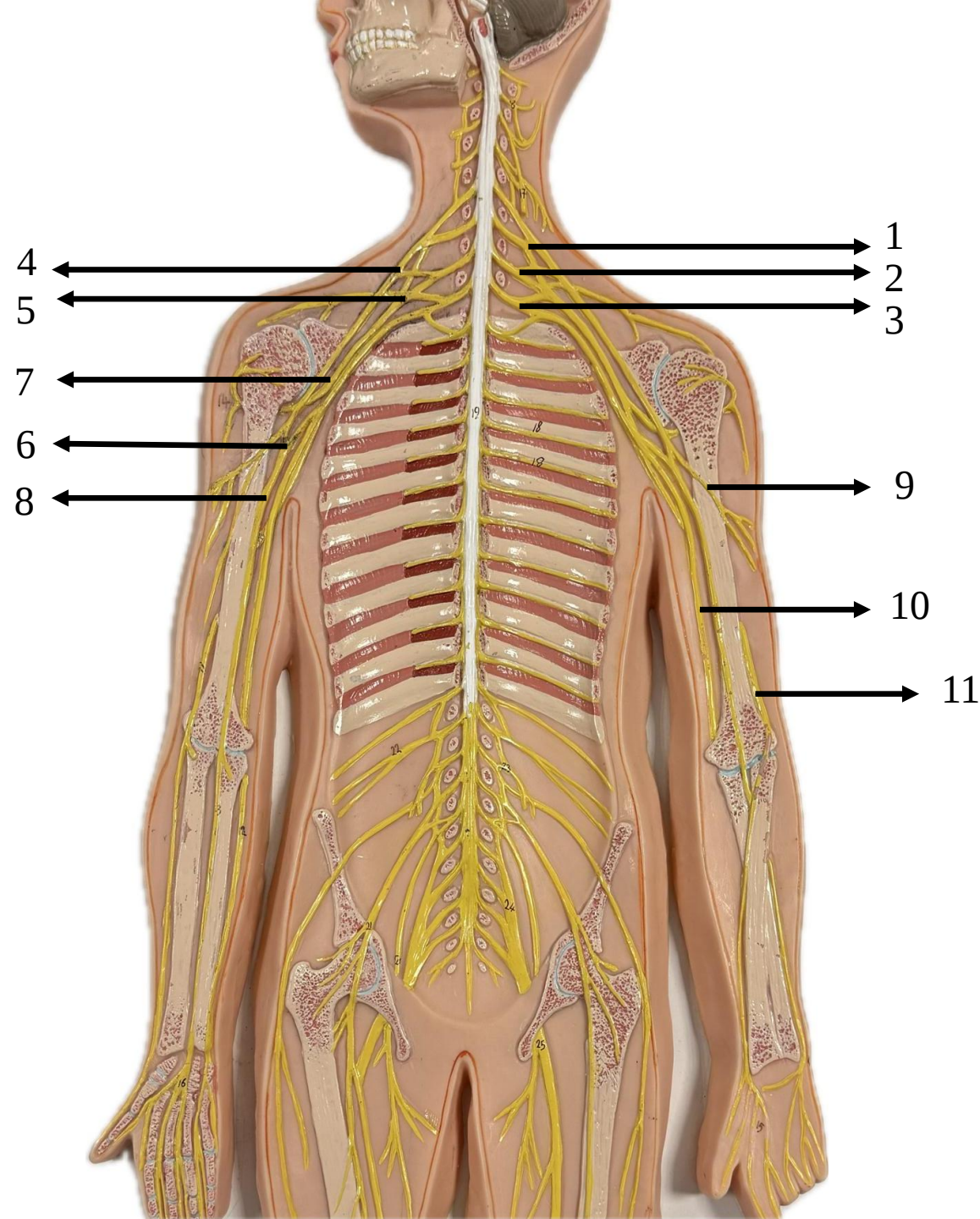

1. Truncus superior
2. Truncus medius
3. Truncus inferior
4. Fasciculus lateralis
5. Fasciculus posterior
6. Fasciculus medialis
7. Nervus axillaris
8. Nervus medianus
9. Nervus musculocutaneus
10. Nervus ulnaris
11. Nervus radialis

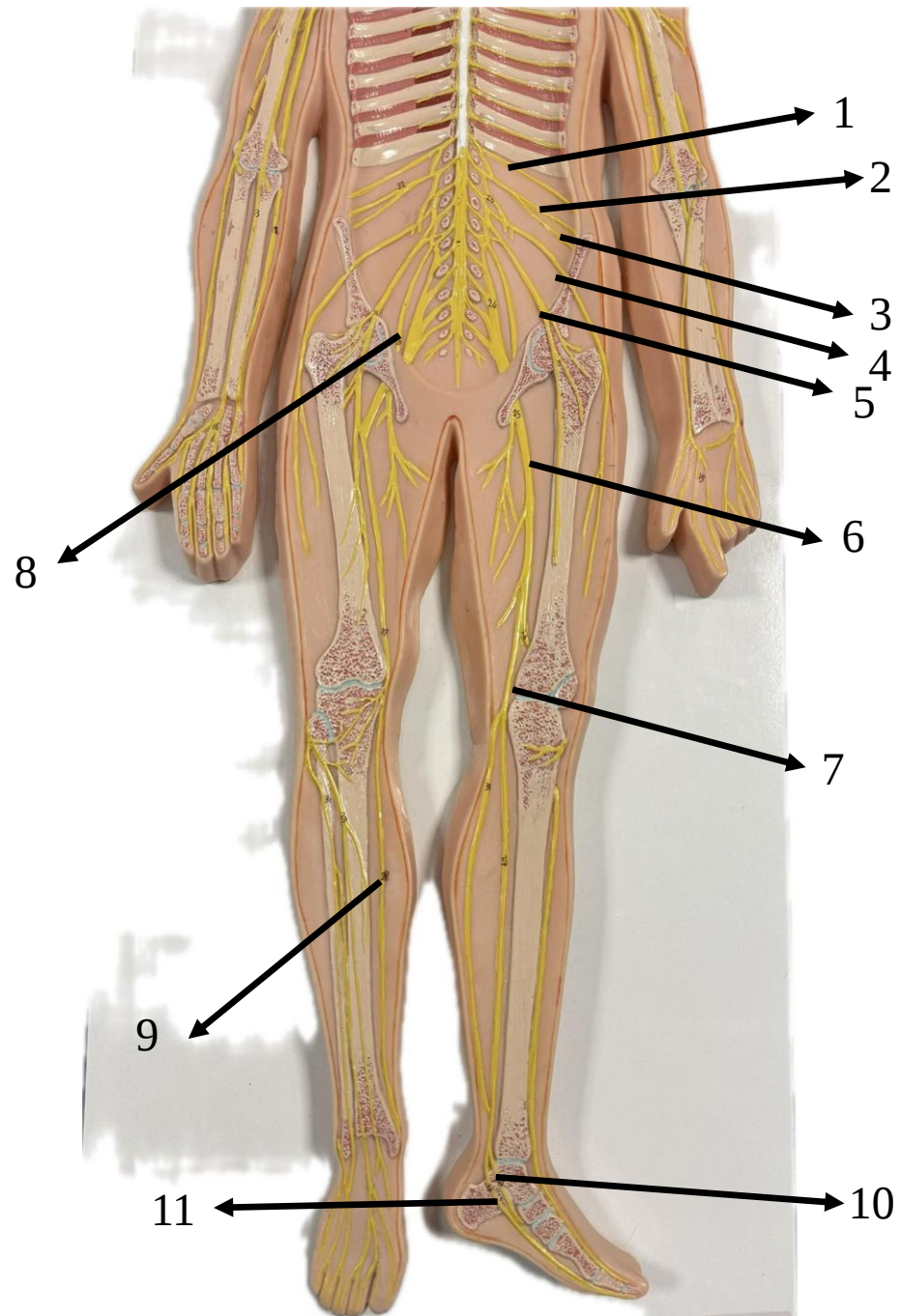

1. Nervus subcostalis
2. Nervus iliohipogastricus
3. Nervus ilioinguinalis
4. Nervus cutaneus femoris lateralis
5. Nervus femoralis
6. Nervus ischiadicus
7. Nervus peroneus communis
8. Nervus obturatorius
9. Nervus saphenus
10. Nervus plantaris lateralis
11. Nervus plantaris medialis

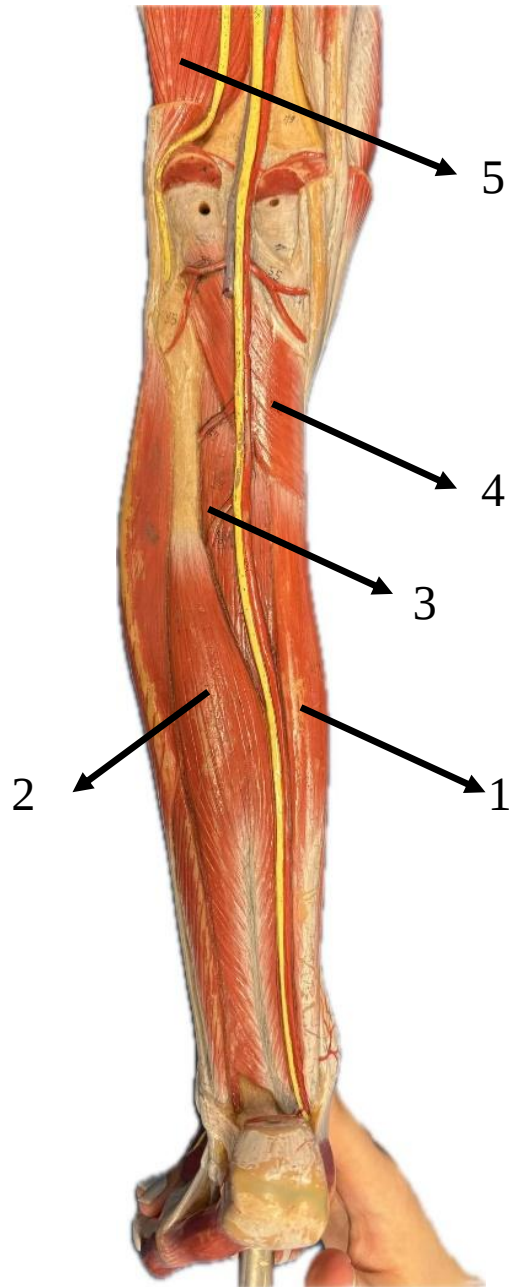

- 1. Musculus flexor digitorum longus
- 2. Musculus flexor hallucis longus
- 3. Musculus tibialis posterior
- 4. Musculus poplitea
- 5. Musculus biceps femoris caput breve

1. Musculus tibialis anterior
2. Musculus tibialis anterior, tendonu
3. Musculus fibularis longus

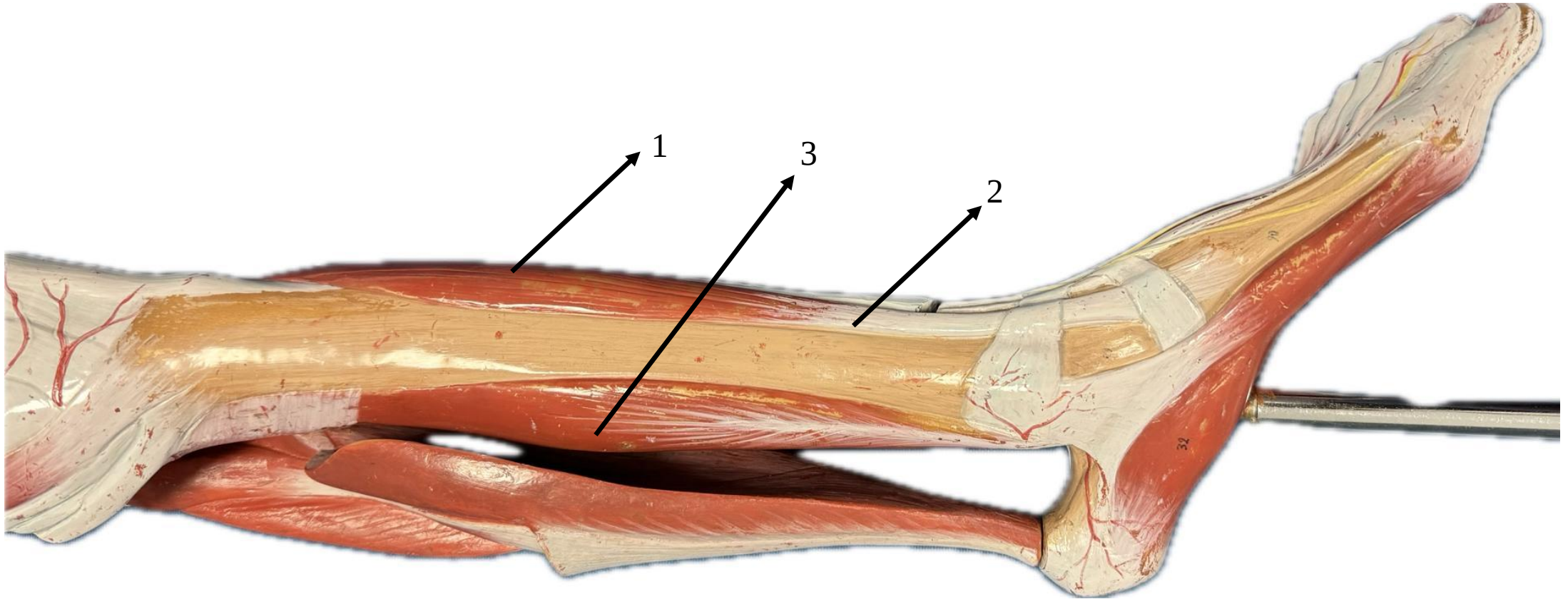

1. Musculus tibialis anterior
2. Musculus extensor digitorum longus
3. Musculus fibularis brevis
4. Musculus fibularis longus
5. Nervus fibularis profundus

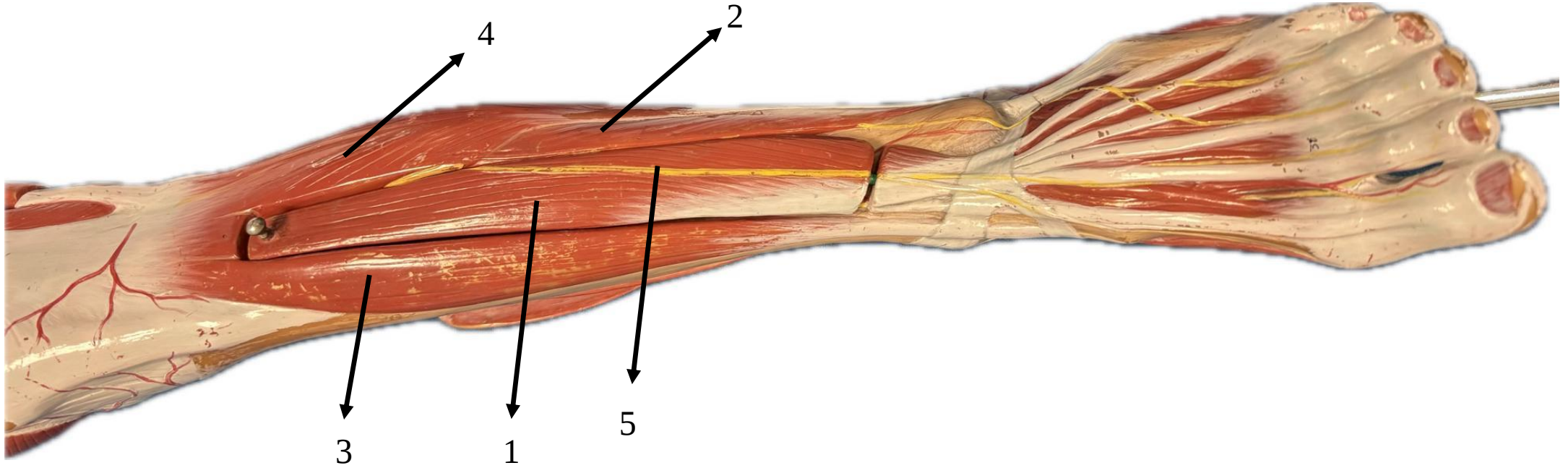

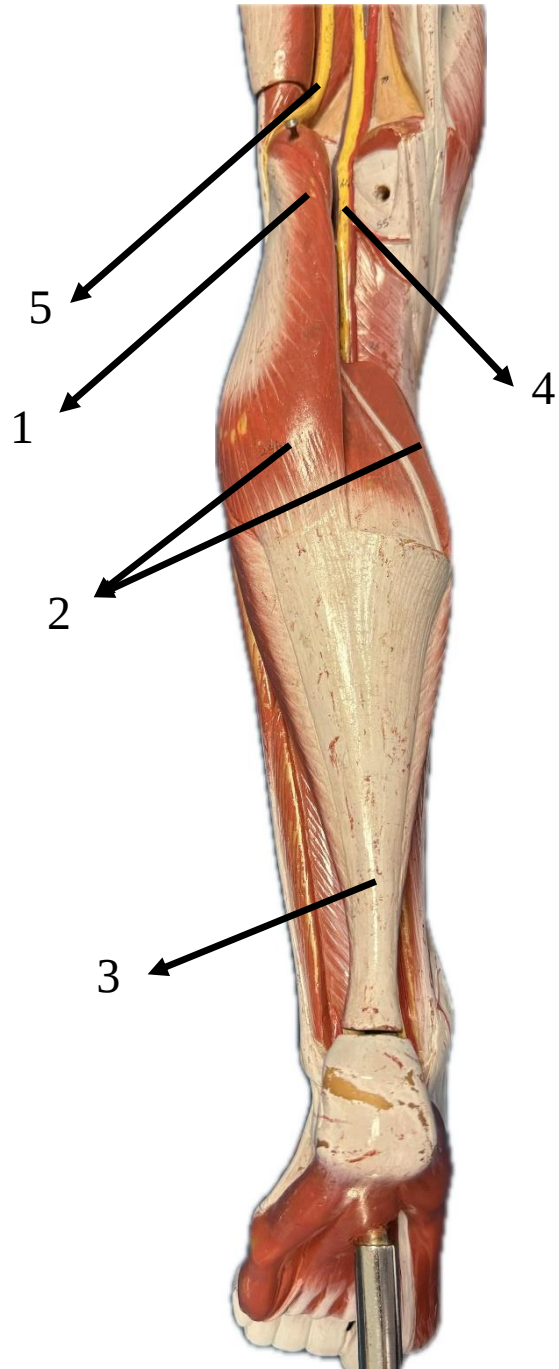

1. Musculus plantaris
2. Musculus gastrocnemius
3. Tendo achilles
4. Nervus tibialis
5. Nervus fibularis communis



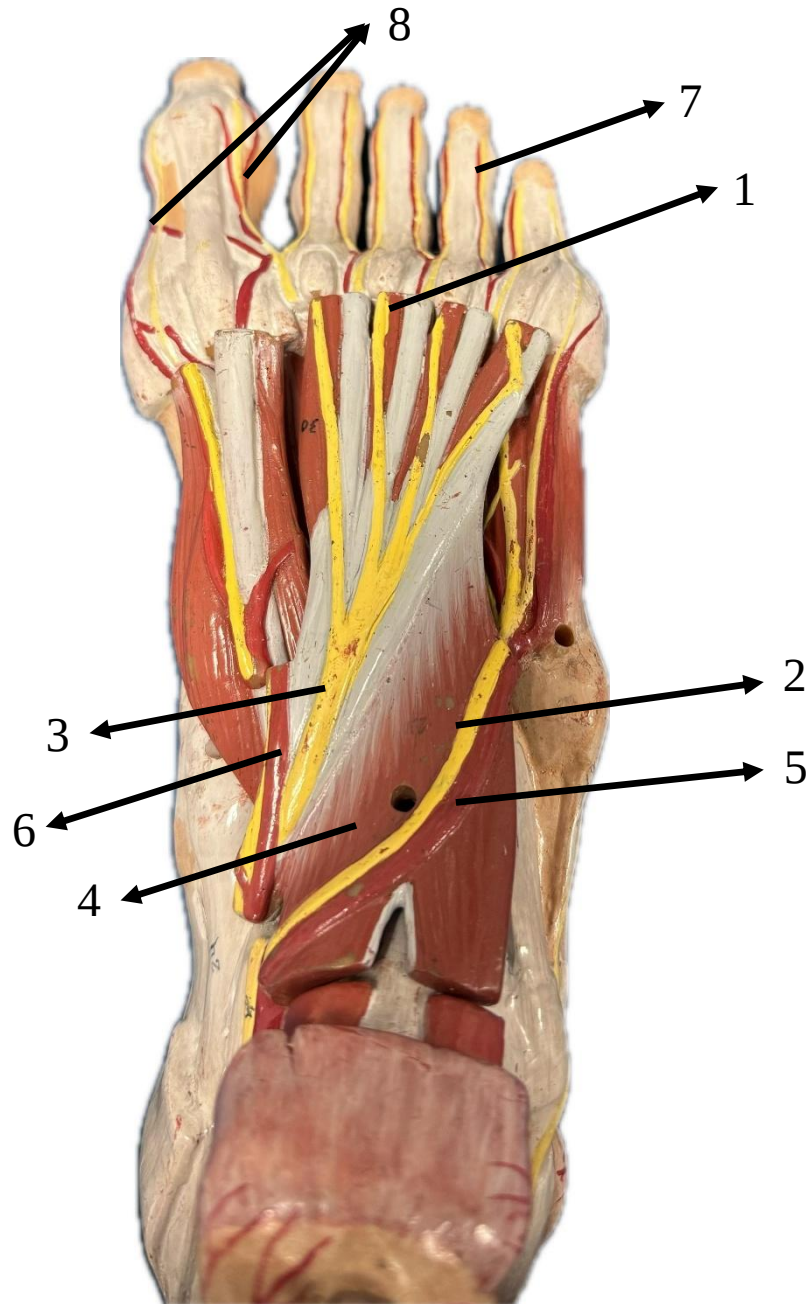

1. Musculi lumbricales
2. Nervus tibialis ramus lateralis
3. Nervus tibialis ramus medialis
4. Musculus quadratus plantae
5. Arteria plantaris lateralis
6. Ramus superficialis
7. Arteriae digitales plantares propriae
8. Arteriae hallucis plantares medialis et lateralis



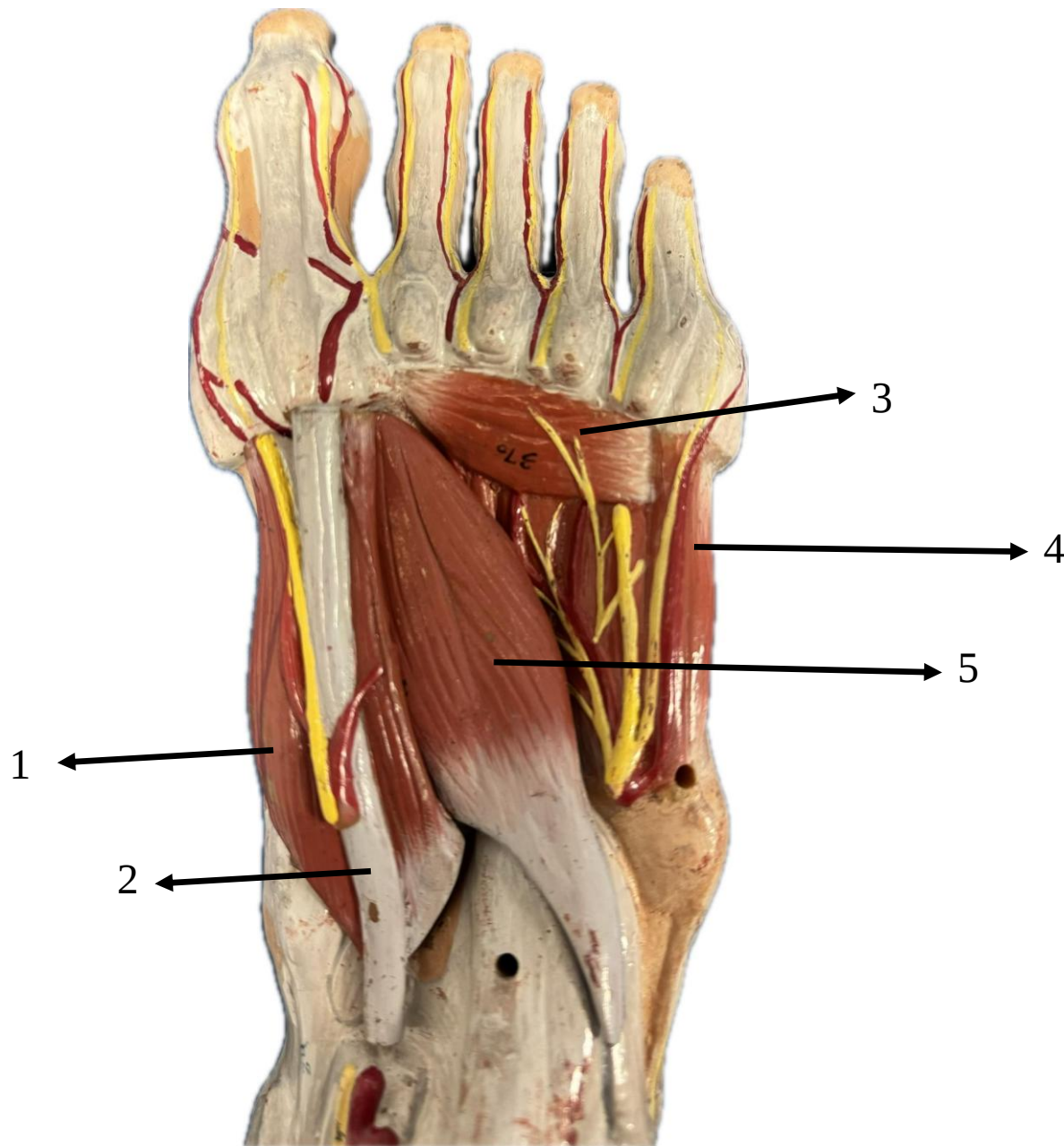

1. Musculus flexor hallucis brevis
2. Musculus flexor hallucis longus, tendo
3. Musculus adductor hallucis pars transversum
4. Musculus flexor digiti minimi brevis
5. Musculus adductor hallucis pars obliqua