ATLAS



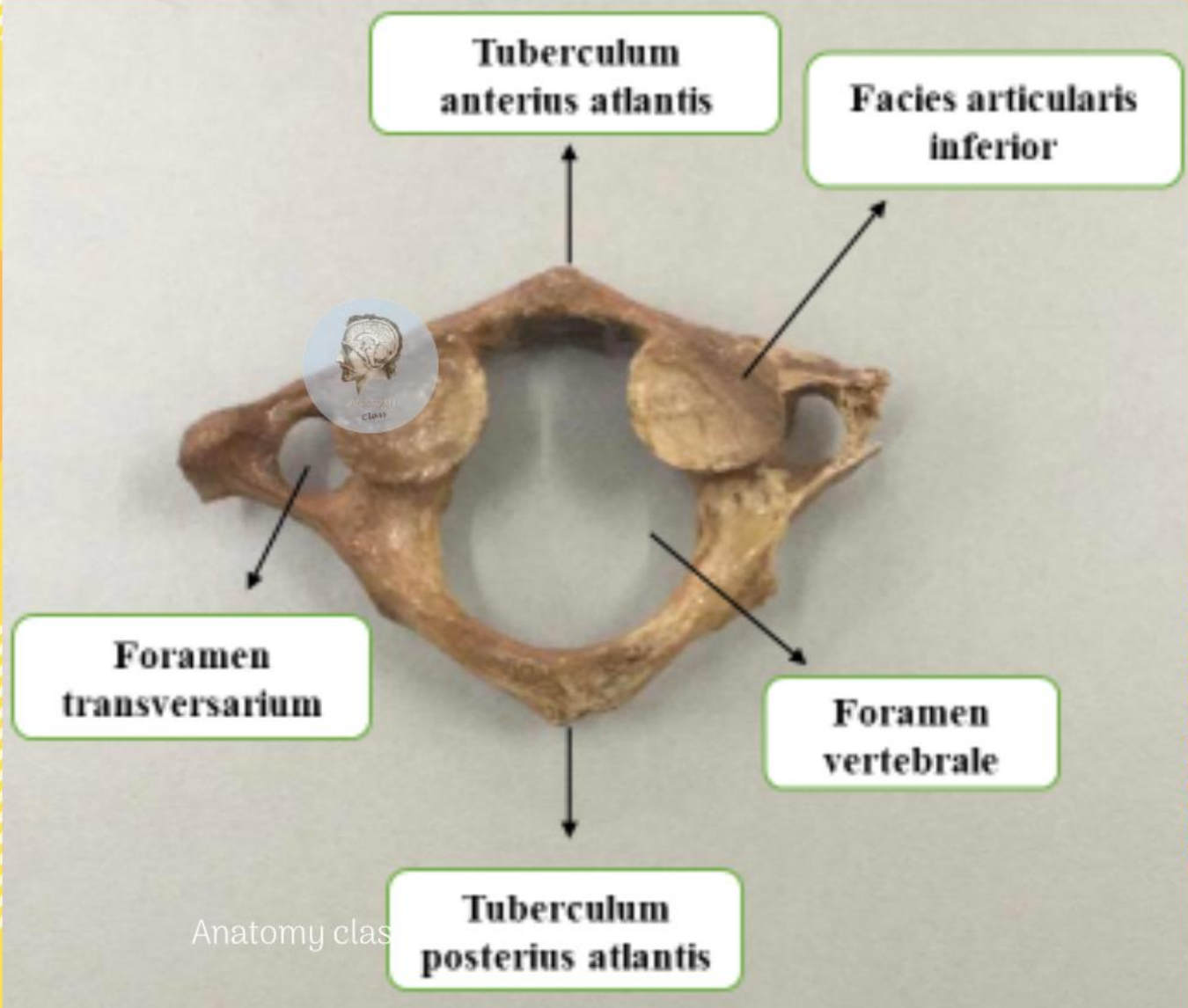

Şekil.<https://www.anatomystandard.com/>

Anatomy class



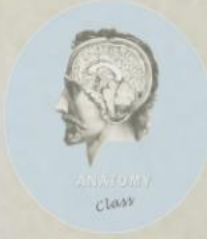

Facies articularis superior

Arcus anterior atlantis

Massa lateralis atlantis

Fovea dentis

Foramen transversarium

Proc. transversus

Sulcus arteriae vertebralis

Massa lateralis atlantis

Arcus posterior atlantis

Şekil.Arifoğlu, Y. (2021). Her Yönüyle ANATOMİ 3. BASKI.



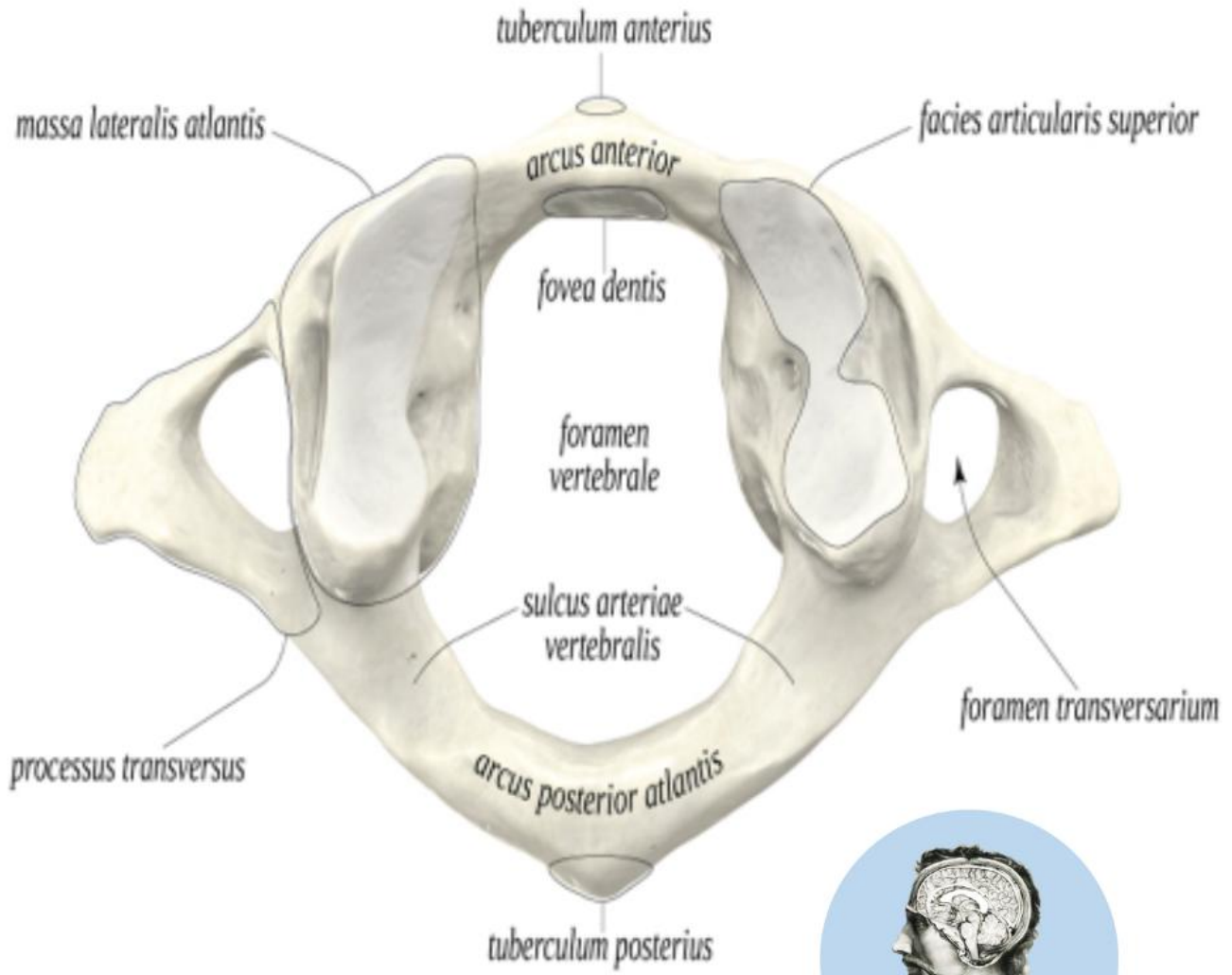

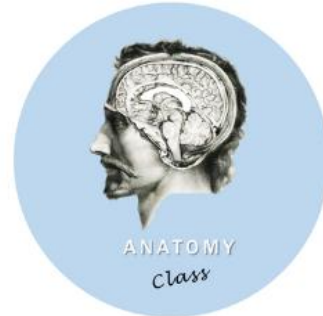

Şekil.<https://www.anatomystandard.com/>

CERVICAL VERTEBRAE

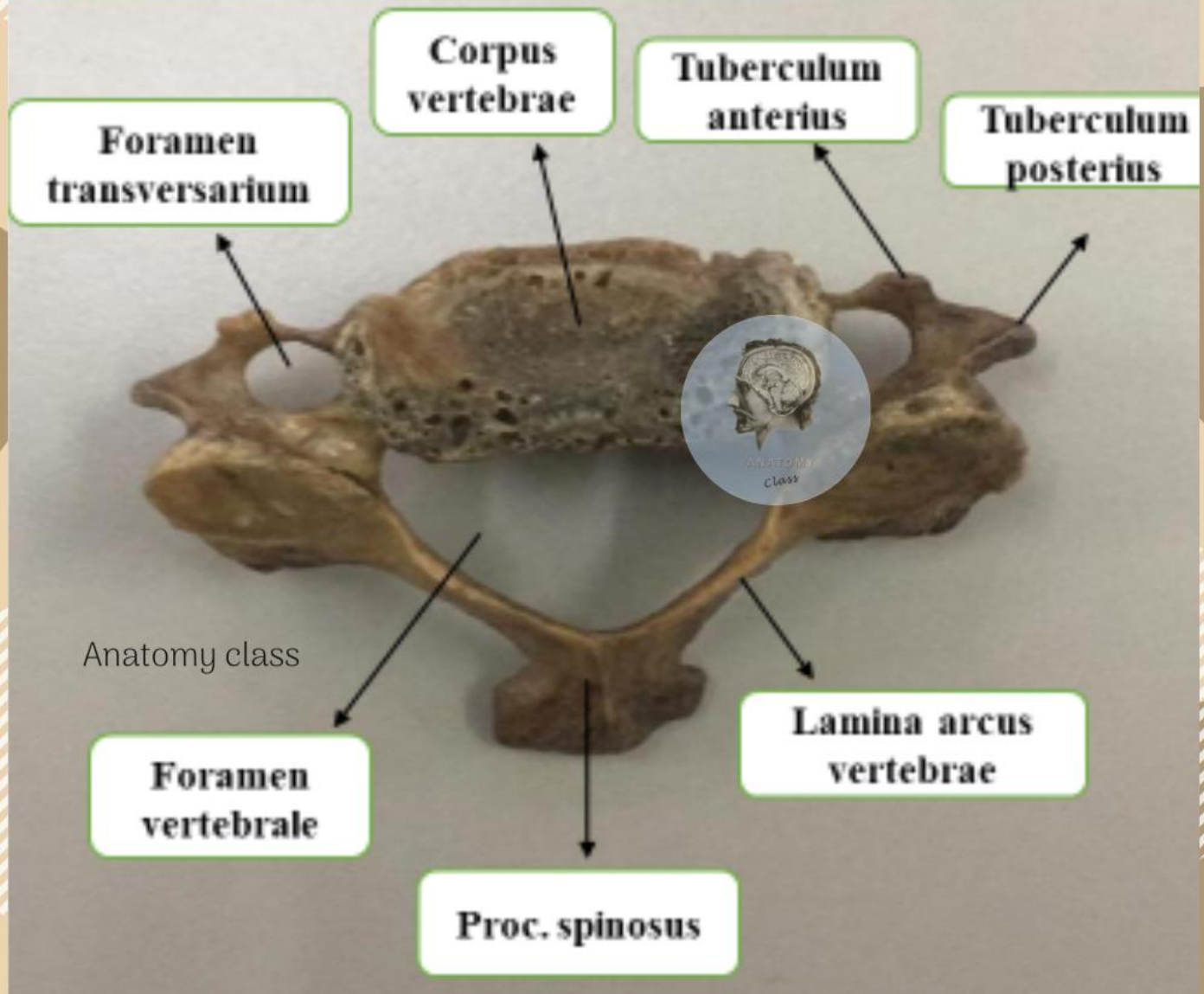

Şekil.<https://www.anatomystandard.com/>

Anatomy class



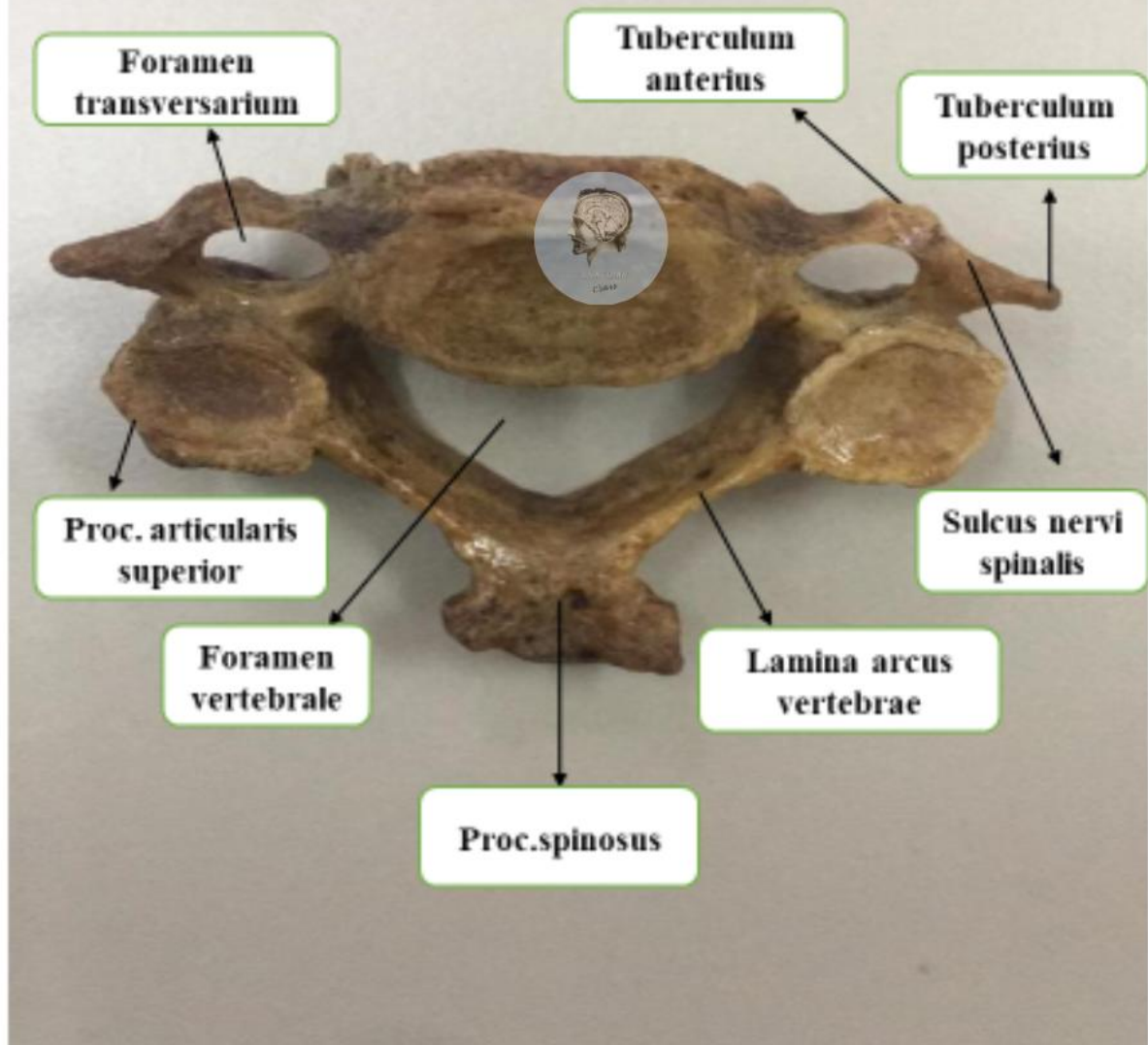

Şekil. <https://www.anatomystandard.com/>

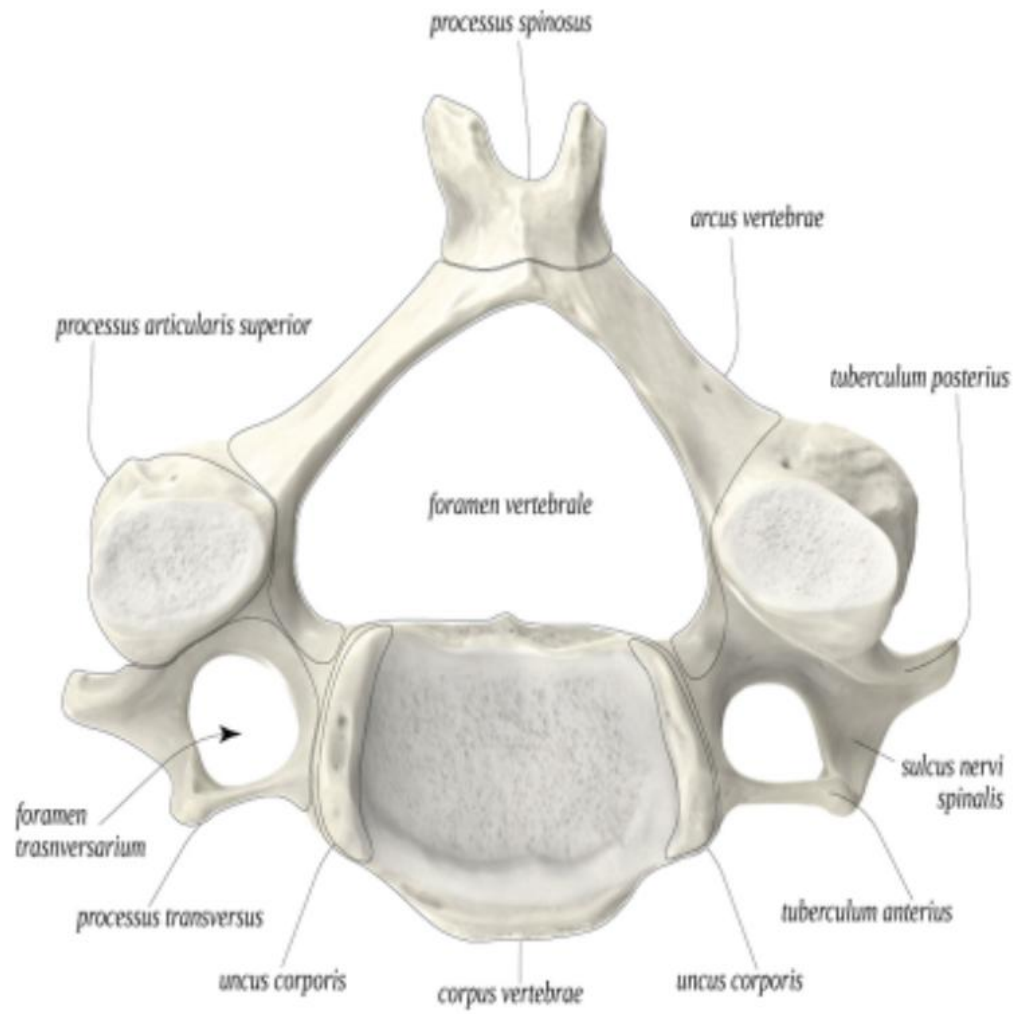

ANATOMY STANDARD

Şekil. <https://www.anatomystandard.com/>

THORACIC VERTEBRAE

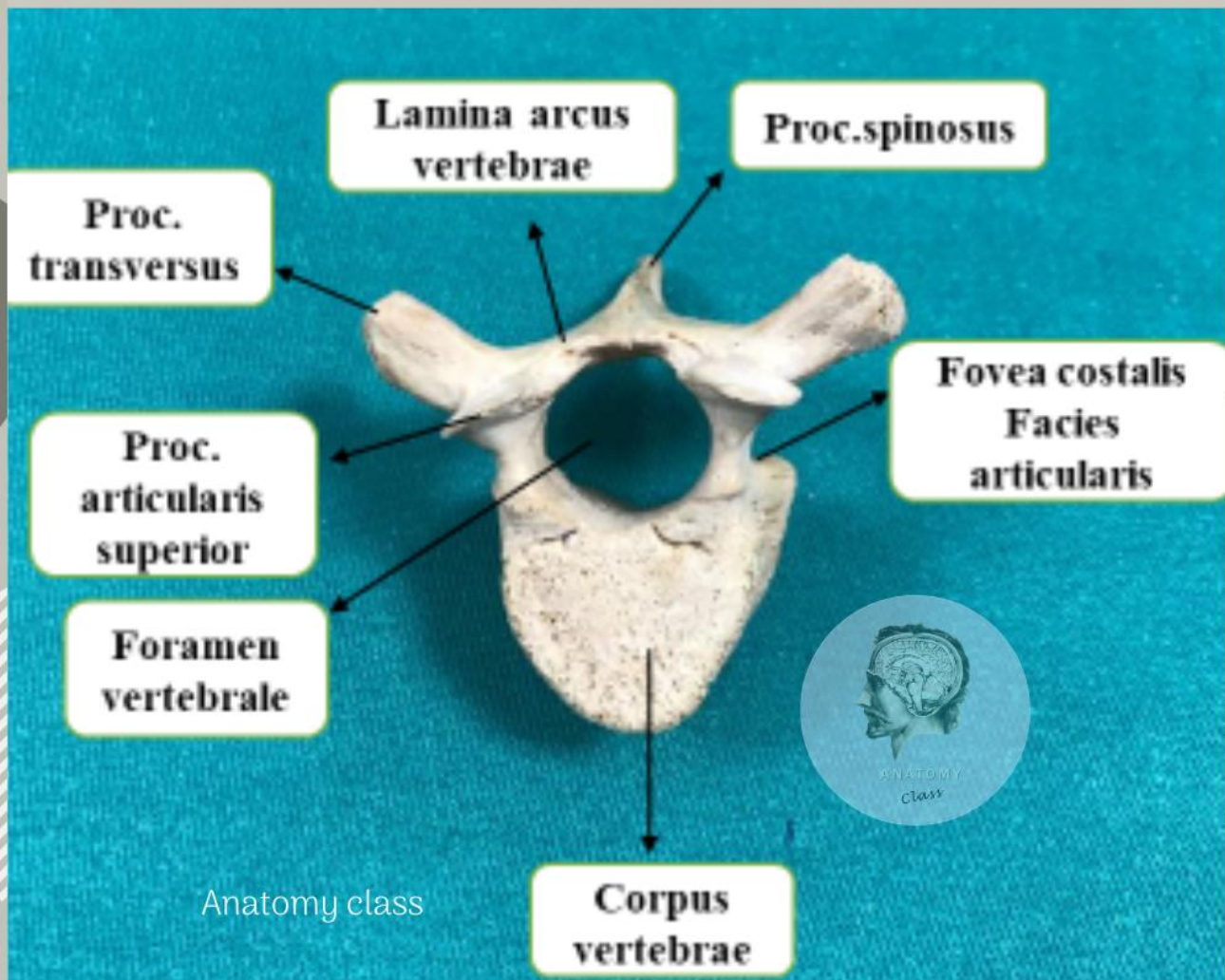

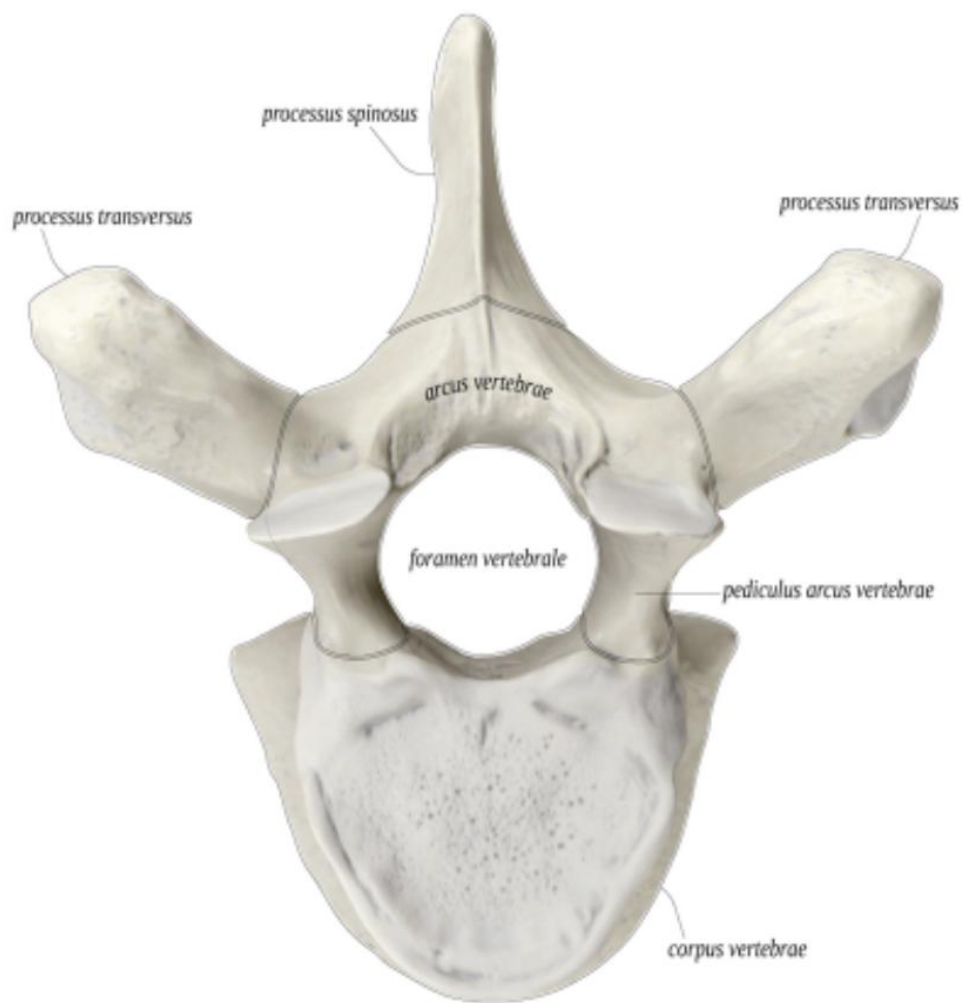

ANATOMY STANDARD

LUMBAR VERTEBRAE

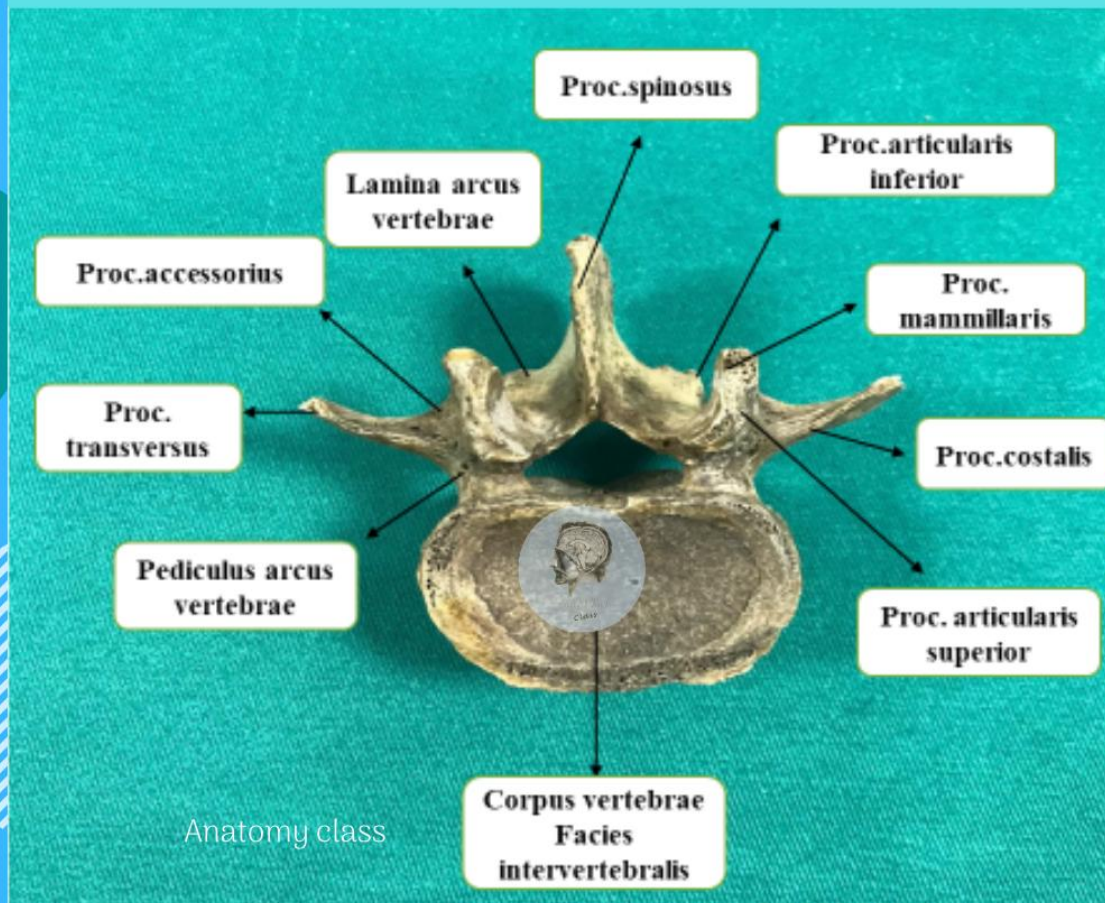

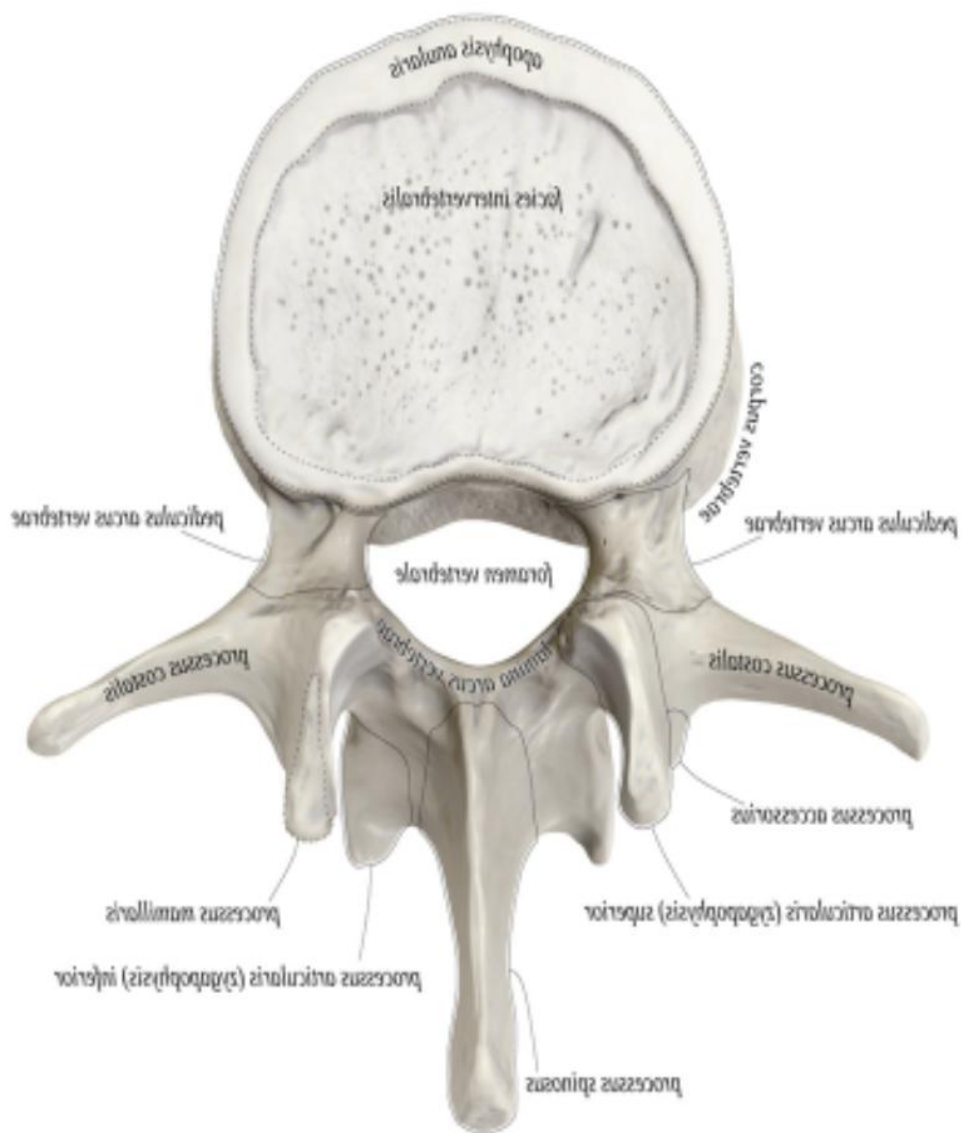

ANATOMY STANDARD

SACRUM





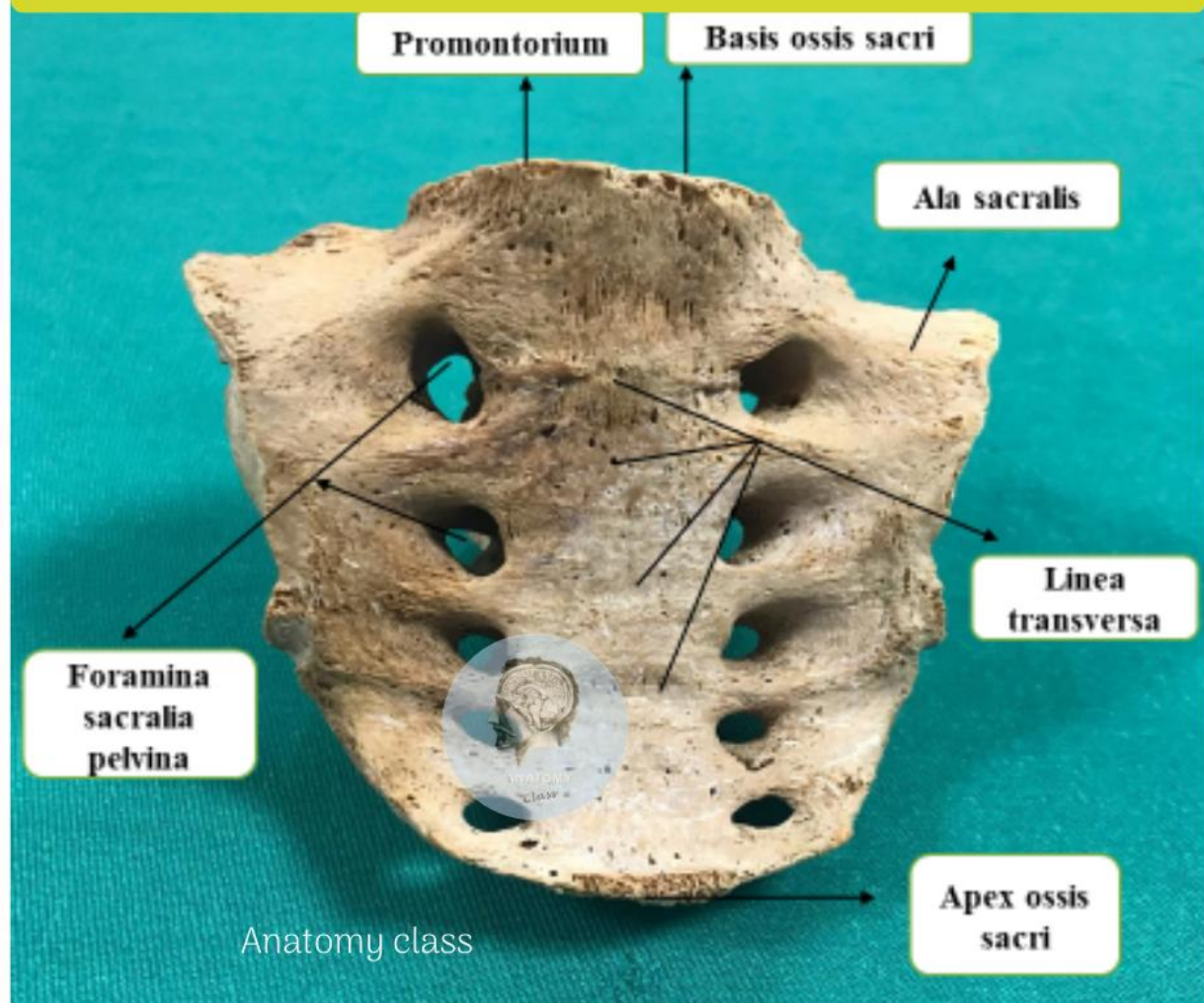

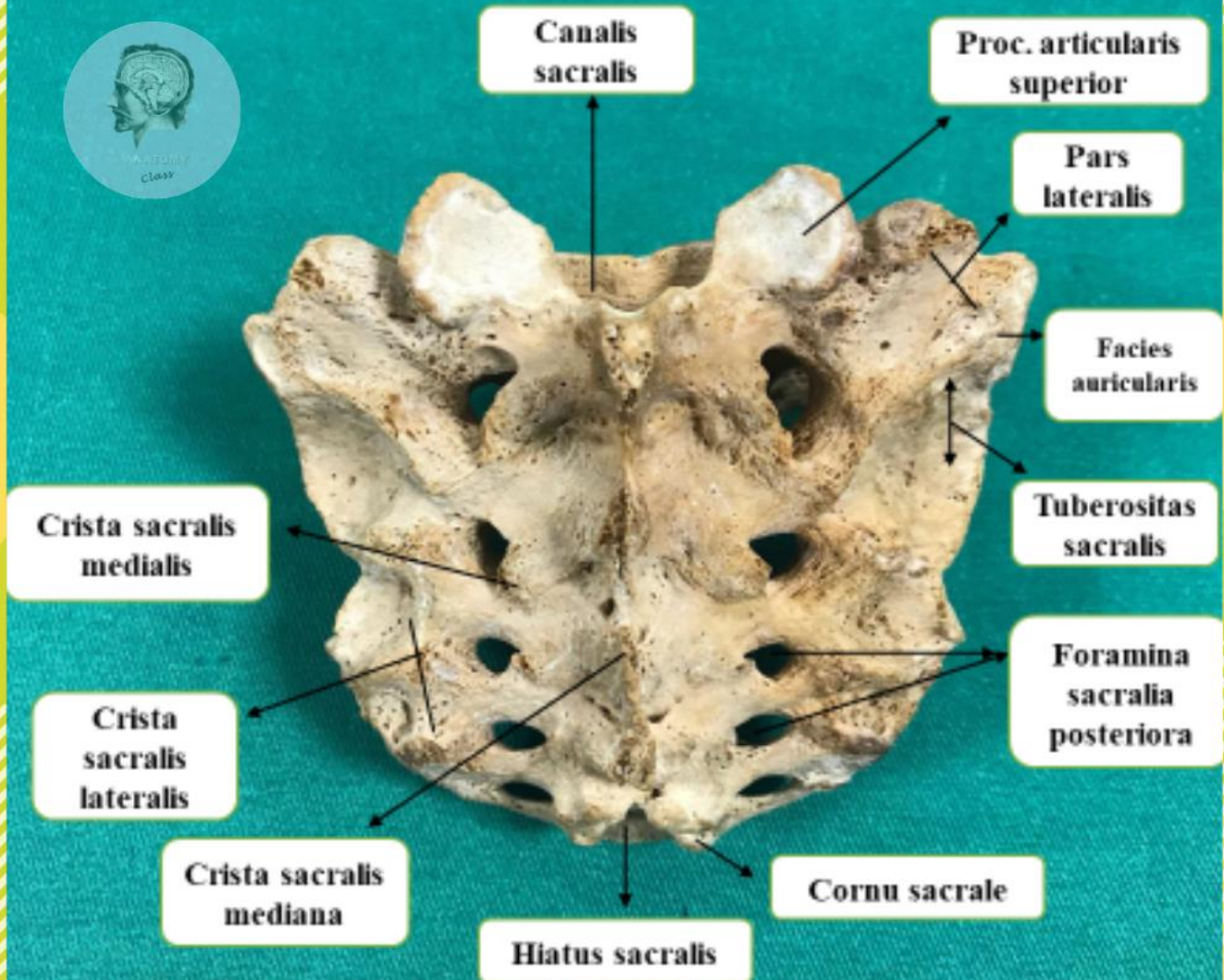

Anatomy class



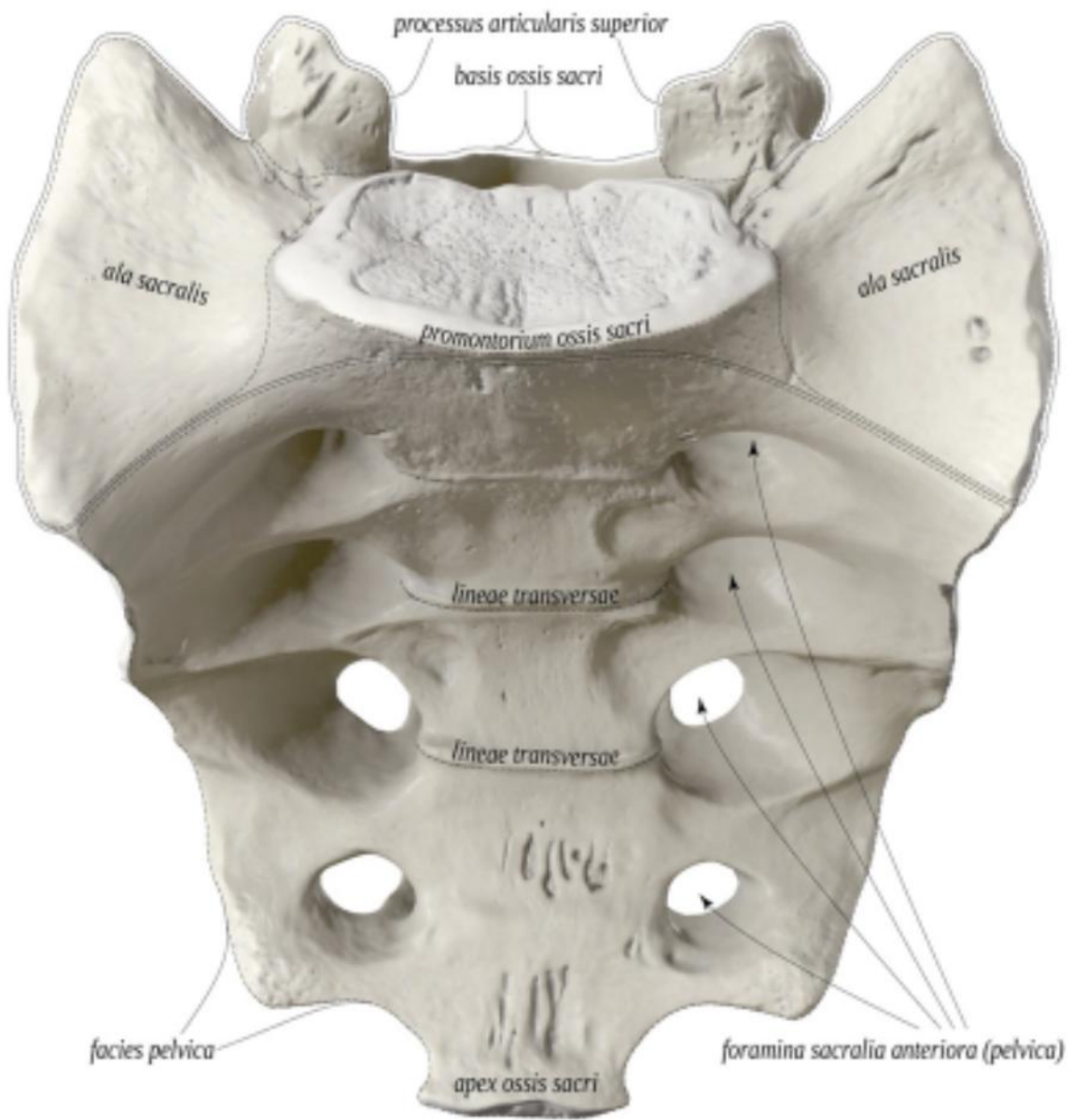

Şekil. <https://www.anatomystandard.com/>