OS COXAE



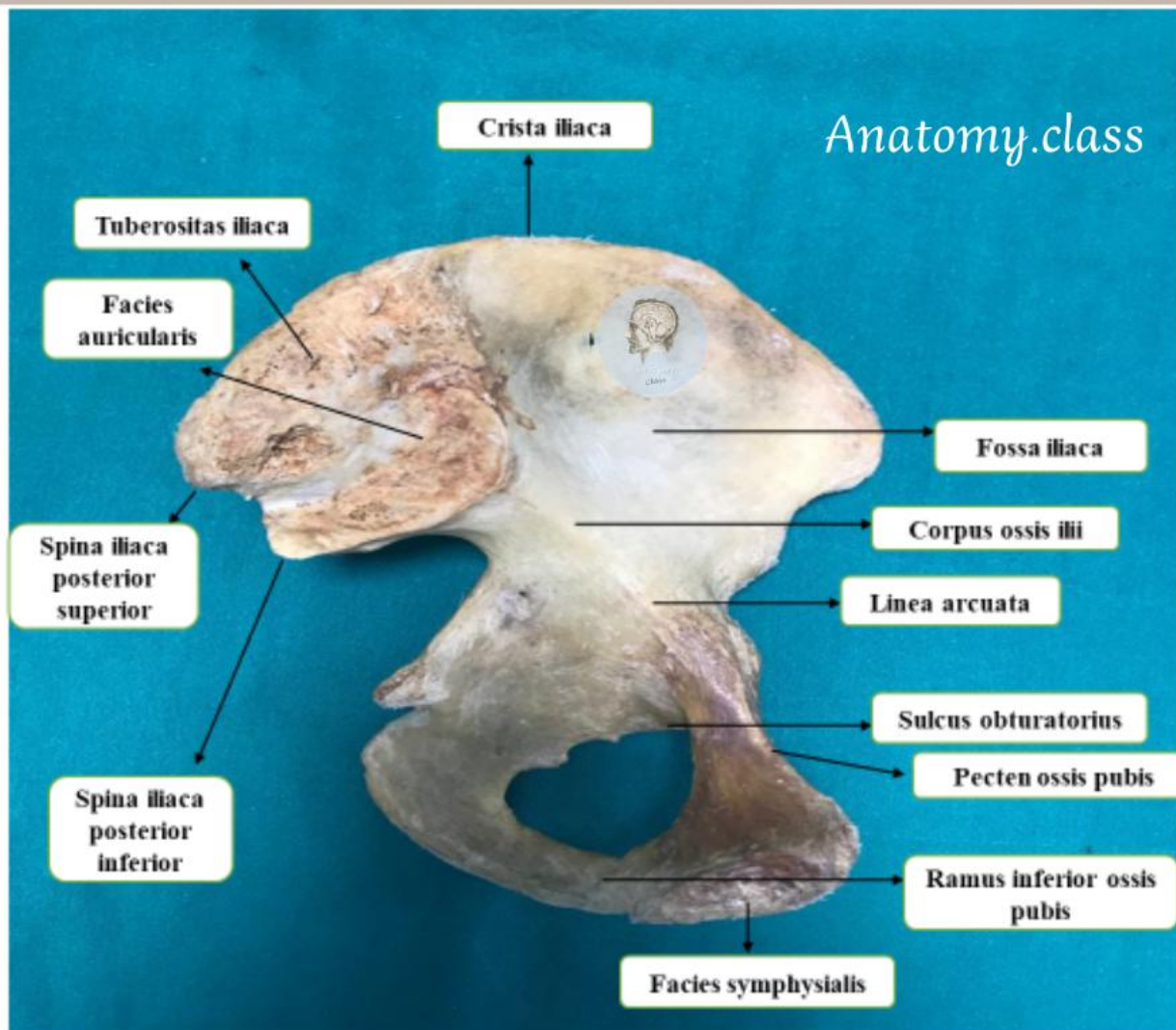

Anatomy.class



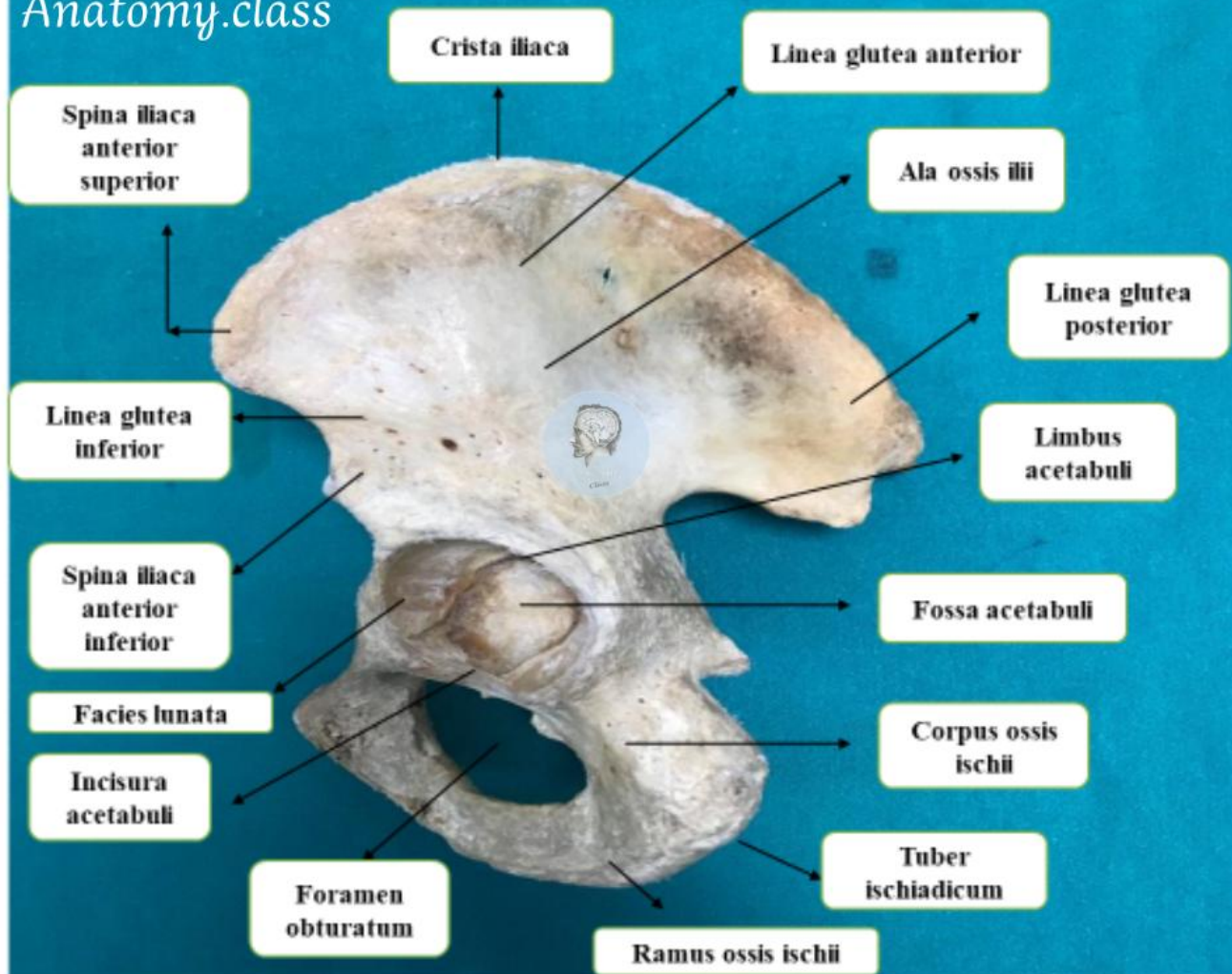

Anatomy.class

**Facies
sacropelvica**

Crista iliaca

Fossa iliaca

**Incisura
ischiadica
major**

**Eminentia
iliopubica**

Spina ischiadica

**Ramus superior
ossis pubis**

**Incisura
ischiadica
minor**

**Ramus ossis
ischii**



Anatomy.class



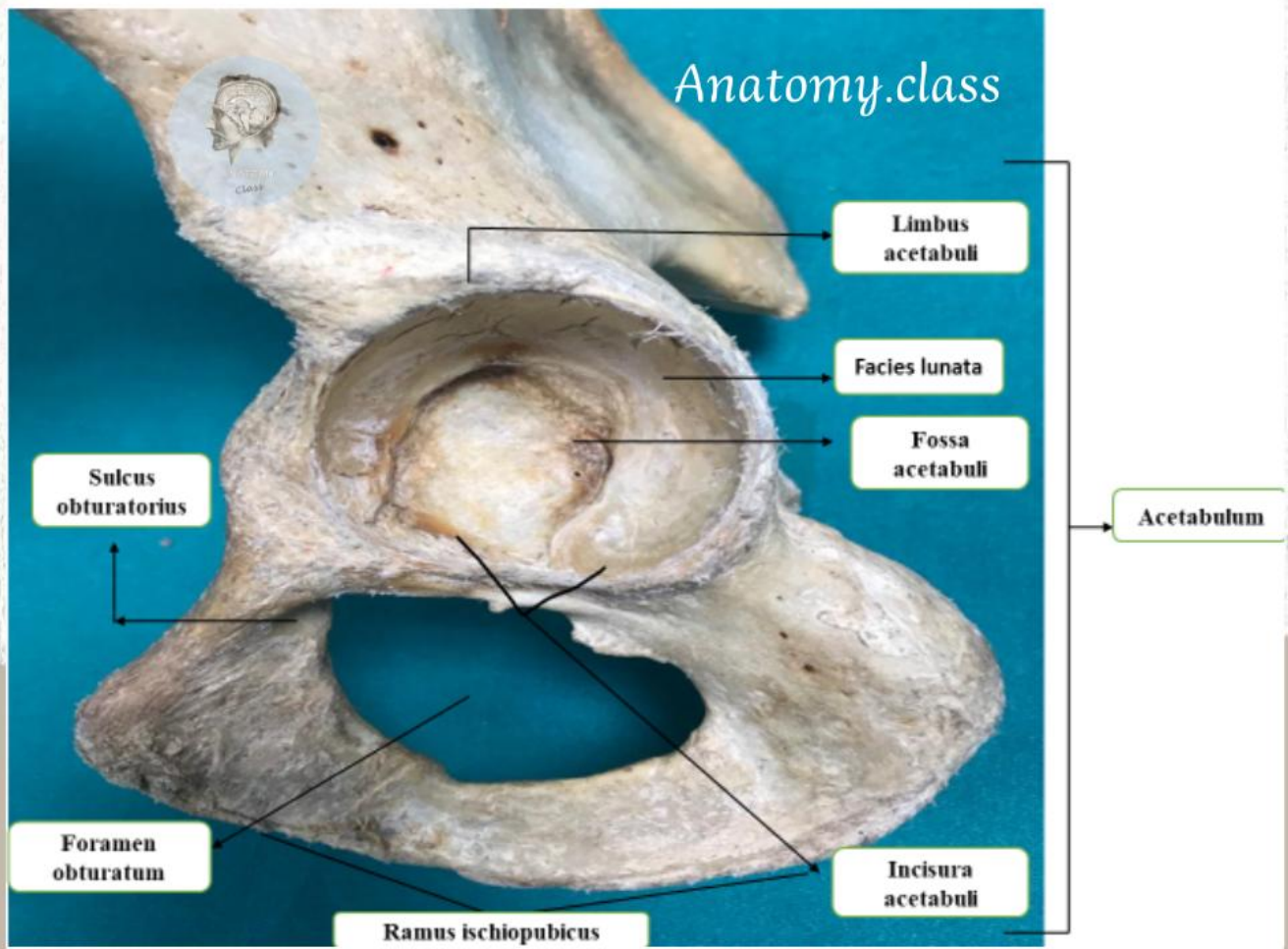

OS FEMORIS



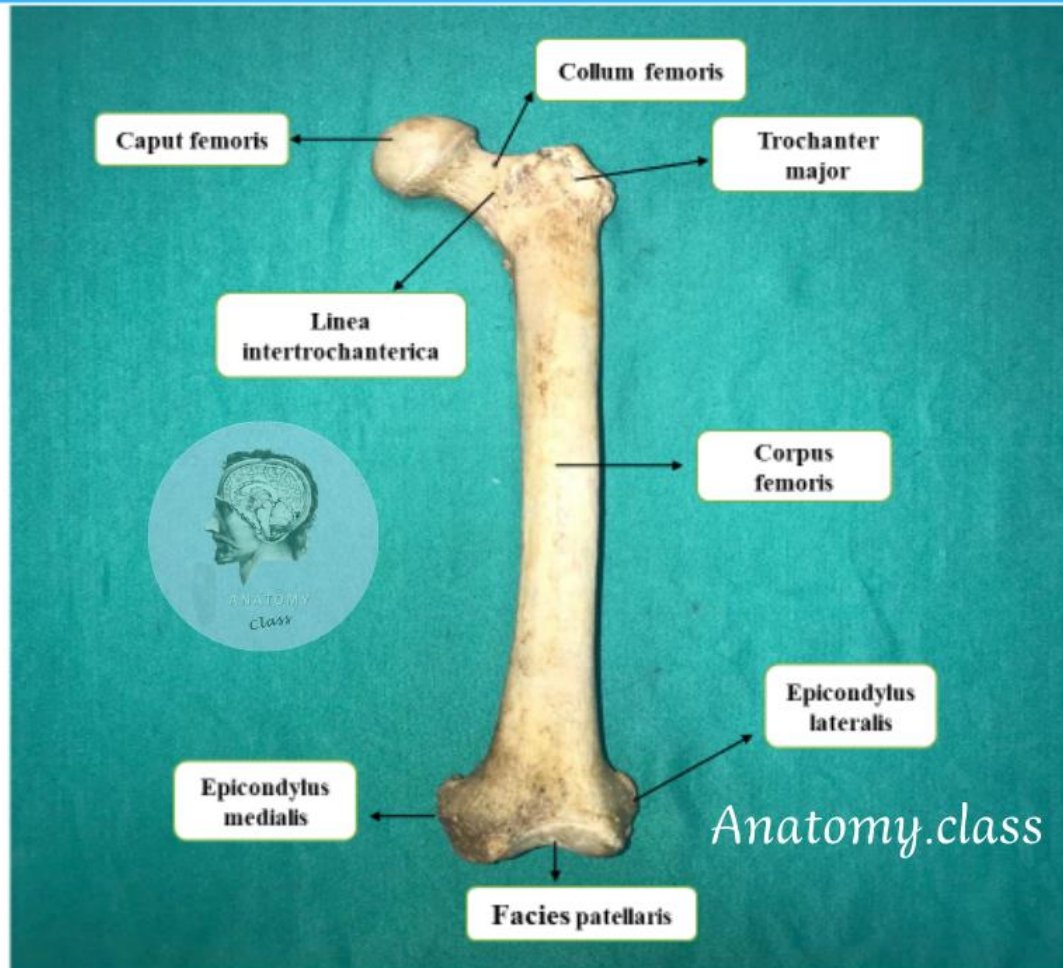

OS FEMORIS



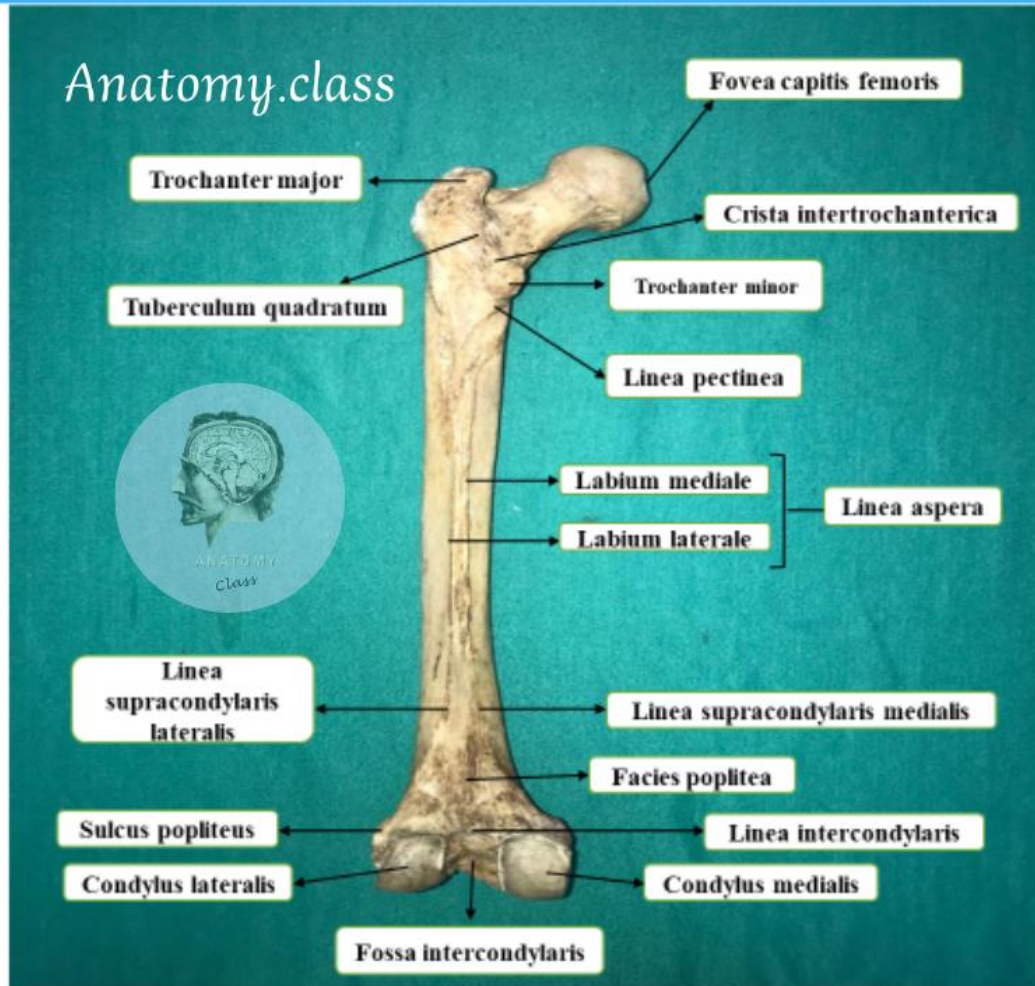

TIBIA



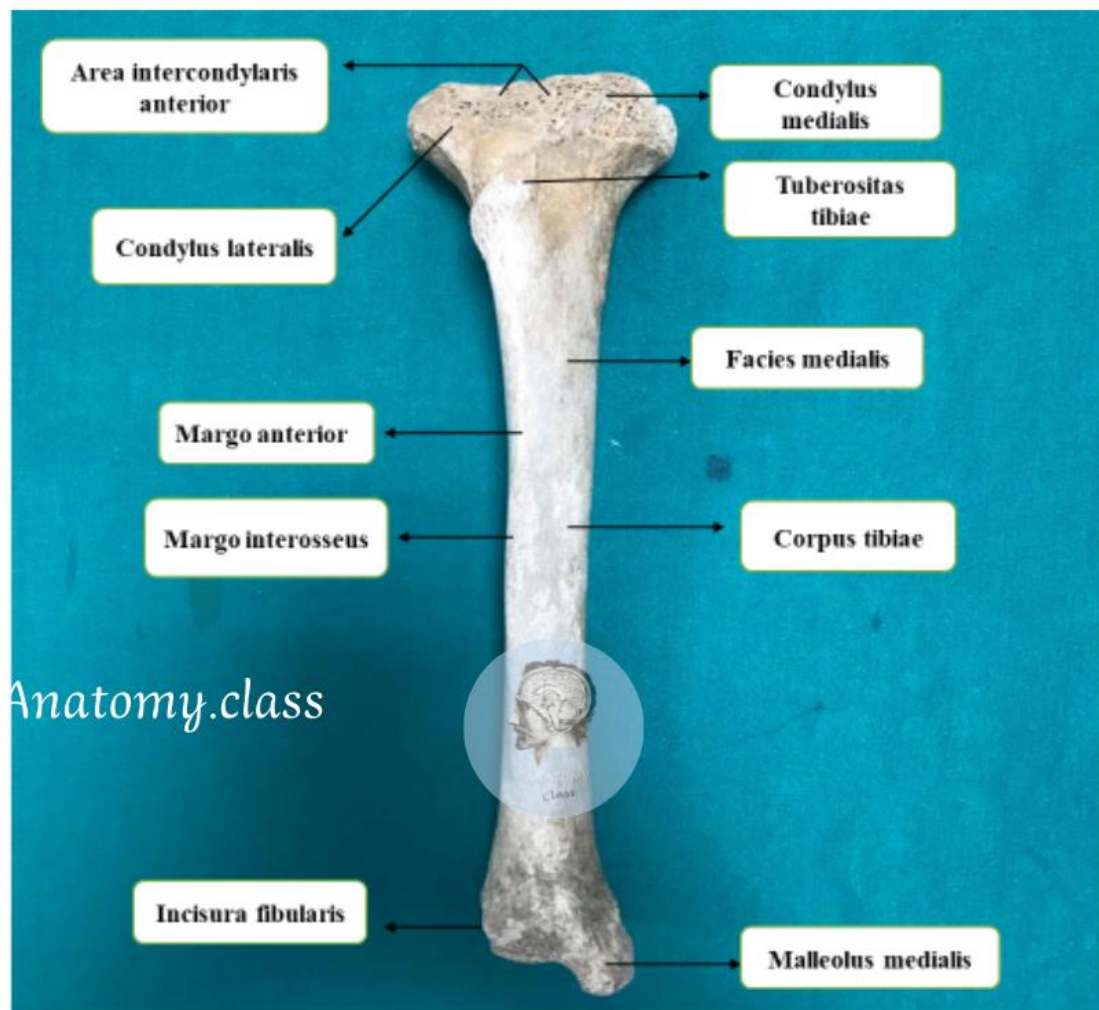

TIBIA

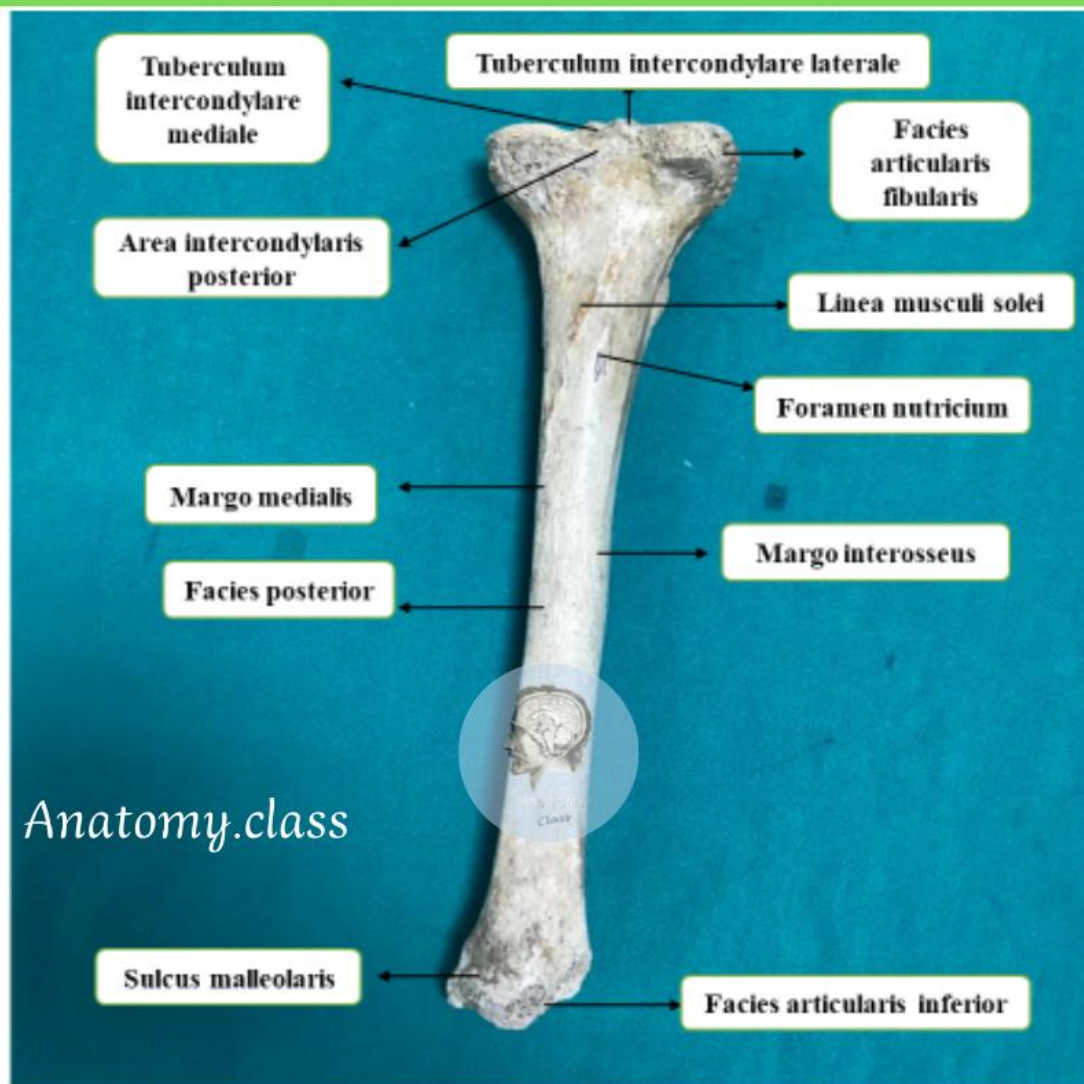

TIBIA

TIBIA

Anatomy.class



CALCANEUS





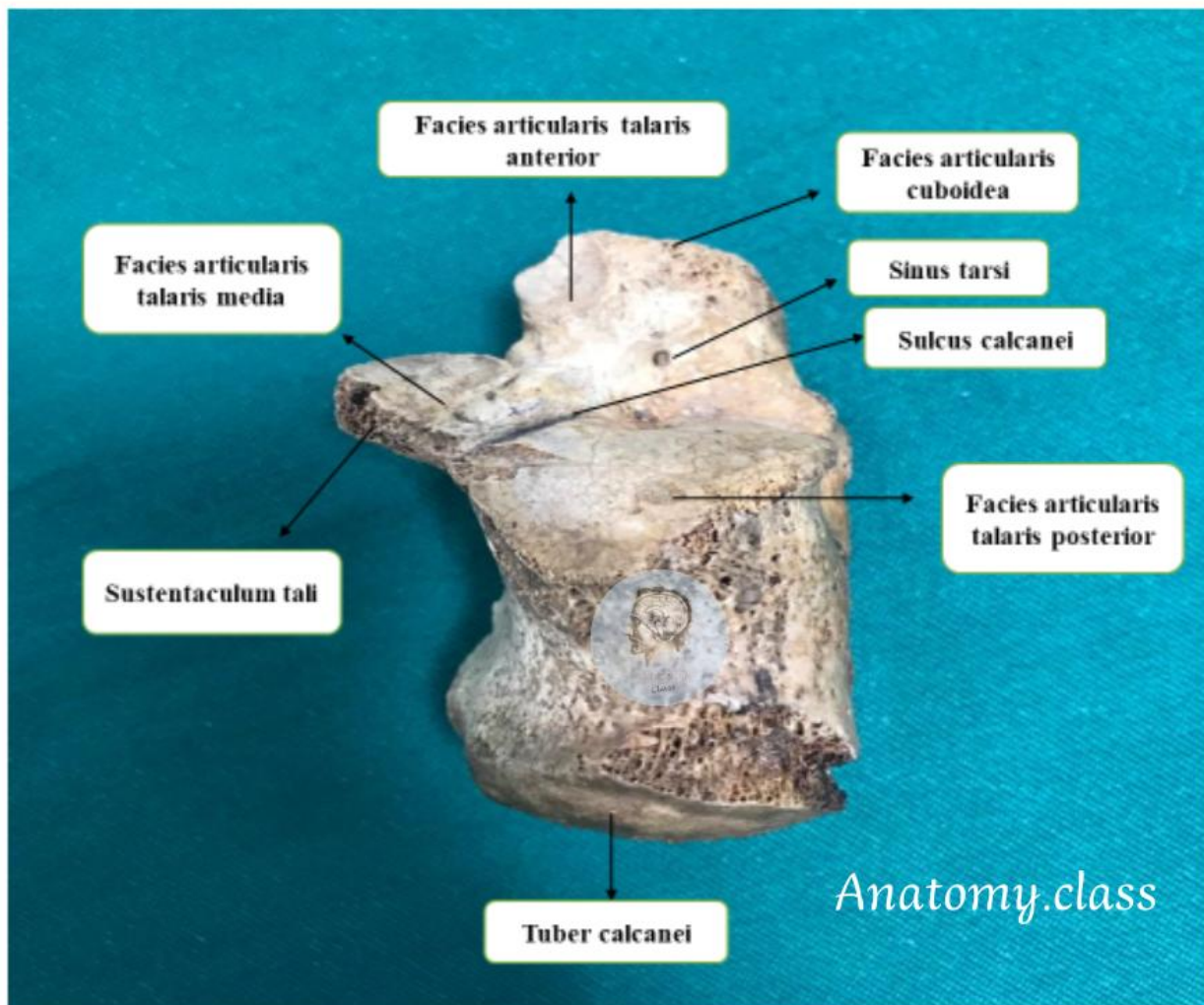

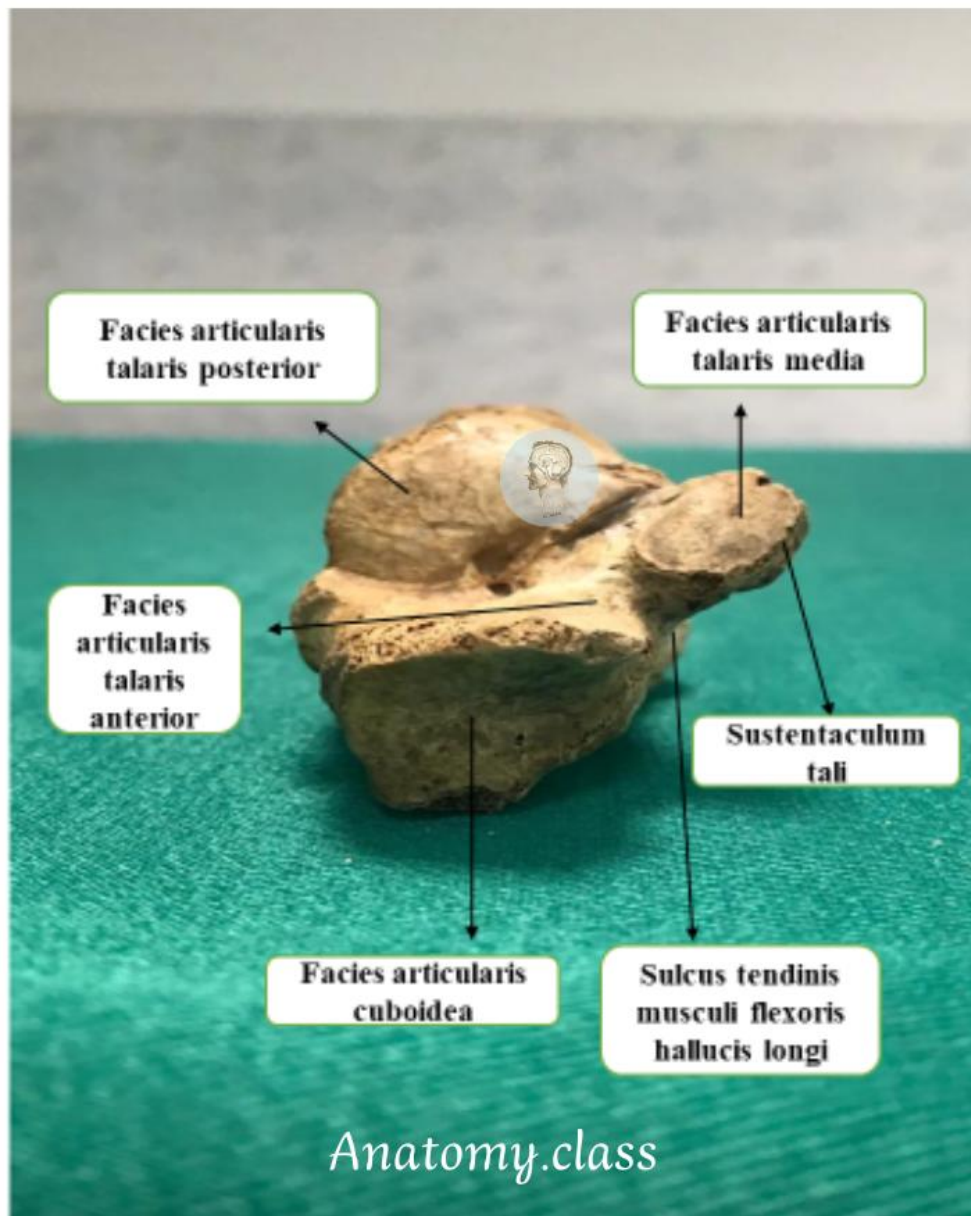

TALUS

Anatomy.class



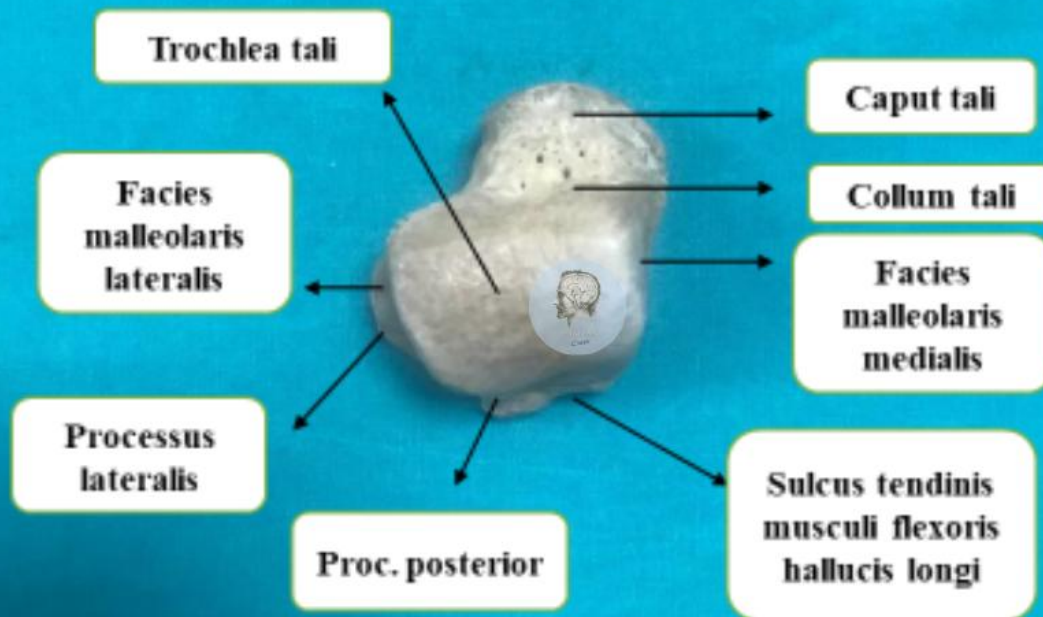

Anatomy.class

